

DR STEPHANIE HACKETT (Orcid ID : 0000-0003-1344-4631)

PROFESSOR CHRIS BUTTERWORTH (Orcid ID : 0000-0002-5025-7467)

Article type : Invited Medical Review

Zygomatic Implant Based Rehabilitation for Patients with Maxillary and Mid-facial Oncology Defects

Keywords: Zygomatic implant, Zygomatic oncology implant, Maxillectomy, Rhinectomy, Prosthesis, ZIP flap

Authors:

- 1. Dr Stephanie Hackett,**
- 2. Dr Basma El-Wazani,**
- 3. Professor Chris Butterworth.**

**Department of Maxillofacial Prosthodontics,
Liverpool University Hospitals NHS Foundation Trust,
Liverpool, UK.**

Corresponding author:

**Professor Chris Butterworth, Liverpool Dental Hospital, Pembroke Place, Liverpool, L3 5PS,
c.butterworth@liv.ac.uk**

Date of submission: 04.01.2020

This article has been accepted for publication and undergone full peer review but has not been through the copyediting, typesetting, pagination and proofreading process, which may lead to differences between this version and the [Version of Record](#). Please cite this article as [doi: 10.1111/ODI.13305](#)

This article is protected by copyright. All rights reserved

Abstract

Objectives: This literature review reports the current evidence for the use of zygomatic implants in head and neck oncology patients for the prosthetic rehabilitation of defects of the mid-face and maxilla. **Methods:** MEDLINE, Embase and Cochrane databases were searched using strict search terms. Two independent reviewers reviewed the articles and applied inclusion and exclusion criteria. **Results:** Literature search revealed 437 articles, and following application of the inclusion criteria, 32 articles were included for analysis. Overall survival rates of 77-100% were reported with few complications, although only 4 centres presented data on 20 or more patients. Primary implant placement at time of resective surgery has been shown to be an effective means of accelerating rehabilitation along with early loading protocols. The role of radiotherapy in implant failure has not been fully elucidated and it is clear that zygomatic implants can be successfully used in the irradiated patient. Providing support for maxillary obturators was the most common use reported with both splinted and unsplinted implants.

Conclusions: Zygomatic Implants provide remote anchorage for a variety of oral and facial prostheses that contribute to the improved function and quality of life for patients being treated for maxillary and mid-facial tumours.

Introduction

Malignant diseases of the head and neck require radical treatment, often resulting in loss of the dentition and supporting structures, facial defects and drastic changes in anatomical form. The implications of this are life-changing, often associated with the loss or hinderance of function, speech, swallowing, and appearance, leading to a detrimental effect on the patient's social and psychological wellbeing. Maxillary and mid-facial defects are complex and can be classified by level using classifications such as that by Brown (Brown & Shaw, 2010) and Okay (Okay, Genden, Buchbinder, & Urken, 2001) to assist in treatment planning, resection, surgical reconstruction and prosthodontic rehabilitation.

In 1998, Professor PI Branemark's team developed the specifically designed zygomatic implant for use in compromised maxillary bone including severe atrophy, congenital defects and tumour resection defects (Brånemark, 1998). In 2001, his team published the first paper (Parel, Brånemark, Ohnell, & Svensson, 2001) on the survival of these implants placed in to the residual zygomatic buttress in patients with maxillary defects to provide prosthetic anchorage. The use of this "remote bone anchorage" concept paved the way

for the development of zygomatic implants in the management of patients with maxillary tumour defects with the high quality bone of the zygoma providing excellent anchorage for long implants cantilevered into the defect to provide prosthetic support and retention.

With advancing techniques in this field, zygomatic implant design has evolved from the traditional implant design with roughened threads throughout the entire length to 'oncology-zygomatic implants' with threads only at the implant apex which engage in the residual zygomatic buttress bone. These modified implants were thus more cleansable when exposed into maxillary and midfacial defect situations. In addition, surgeons have continued to evolve the techniques to use these implants intra-orally and extra-orally to improve the quality of prosthodontic and prosthetic facial rehabilitation.

Whilst the implementation of zygomatic implant treatments in head and neck cancer patients is an evolving and increasingly popular technique, there is still a paucity of evidence available in the literature reporting useful data regarding techniques, implant survival, prosthetic variables as well as the influence of important decision making variables such as timing of placement, loading and the effects of radiotherapy on treatment success. The purpose of this literature review is to attempt to assimilate the available data and provide recommendations for clinical application.

Aims

The aim of this literature review is to review the published evidence for the use of zygomatic implants in head and neck oncology patients to rehabilitate maxillary and midface defects. Table 1 lists the PICOS criteria used in establishing the research question. The specific areas of focus during the review were:

- To examine trends in current protocols for the placement of zygomatic implants to retain midface and oral maxillary prostheses.
- To examine the survival of zygomatic implants in head and neck oncology patients published in case series and cohort studies. This included looking for differences in survival of those implants placed at primary oncology surgery compared to those placed at a later timepoint, in patients who had and had not received radiotherapy and in patients with differing prosthetic loading times.
- To examine the specific uses of zygomatic implants in the support and retention of the final prosthesis.

- To analyse published case reports and articles where zygomatic implants have been provided to ascertain innovative or developing techniques, trends in types prostheses provided and speed of prosthesis delivery from the time of implant placement.

Materials and methods

MEDLINE and Embase databases were searched using the following search terms: head and neck OR oral OR maxillofacial OR craniofacial OR jaw OR maxill* OR nasal OR naso*maxilla* OR zygoma* OR midfac* OR cancer OR tumour OR tumor OR malignan* OR obturat* OR rehabilitat* OR reconstruct* OR prosth*) AND (zygoma* AND (implant OR implant-support*)) NOT atroph*. No date limit was set on the search to maximise the amount of data collected.

We also searched the entire Cochrane Library database for all dates to 6th October 2019 using the keywords: implants AND oral cancer.

Two independent reviewers (SH and BE) reviewed the titles and abstracts from all articles produced by the searches. Full text articles were reviewed of articles which were unclear from the titles or abstracts and were only included if both reviewers agreed that the article met the inclusion criteria. Hand searching of reference lists of included articles was also performed to check for additional articles which were not found in the original searches.

Included papers were those which reported on zygomatic implant placement in head and neck oncology patients. Implants could be of either zygomatic or zygomatic-oncology types. Included articles could be from randomised and non-randomised control trials, cohort studies, case-control studies, case reports and reviews only. All papers included were written in English.

Exclusion criteria included articles referring to or investigating diseases or patient status other than head and neck cancer, that did not include the placement of zygomatic implants or where authors had placed dental implants in the zygoma, referring to diagnostic or imaging studies, where there was insufficient data on zygomatic implant survival or number of head and neck cancer patients in the study and those that were not written in English language. Duplicate articles were removed. Articles which included head and neck cancer and non-oncology patients were only included if the presented patient data allowed extraction of oncology patient outcomes.

For this review, 'implant failure' includes complete loss of the implant only. 'Complications' refer to issues arising around or involving an implant in situ. Articles which reported the outcomes of greater than or equal to 4 head and neck cancer patients with zygomatic implants were considered as case series and those which reported the outcomes of 1-3 patients were considered as case reports.

Results

The search term produced 432 articles from MEDLINE and Embase and 5 articles from the Cochrane Library database. Following application of the inclusion/exclusion criteria, 12 case series and 20 case reports were included for review, which included 10 case series and 15 case reports relating to maxillary rehabilitation, and 2 case series and 5 case reports relating to midface (extraoral) rehabilitation (Figure 1).

Table 2 and Table 3 give an overview of the case series and case reports included in this review. Most studies reported retrospective data, with the exception of the studies by Butterworth (Butterworth, 2019) and Pellegrino et al (Pellegrino, Tarsitano, Basile, Pizzigallo, & Marchetti, 2015) which were prospective in nature. Studies ranged remarkably in sample size from 4 to 49 patients, with a total of between 9 to 131 zygomatic implants placed in head and neck cancer patients. Only 4 studies presented data including 20 or more patients. Follow up periods ranged from 0 to 163 months.

Midface rehabilitation using zygomatic implants

Standard length implant placement in the midfacial region has long been used to retain nasal prostheses with implants placed mainly in the nasal floor. Zygomatic implant placement in the horizontal plane is a more recent concept, first reported by Bowden in 2006 (Bowden, Flood, & Downie, 2006) as a rescue procedure following failure of nasal floor implants providing remote anchorage in to the zygomatic buttress (Figure 2). Only one large (n=28 patients) (Scott, Kittur, Evans, Dvogsalski, & Hodder, 2016) and one small (n=5) study (Ethunandan, Downie, & Flood, 2010) have reported on the survival of zygomatic implants for midfacial prostheses. In addition, a prospective series (Butterworth, 2019) reported on their use with both primarily and secondarily placed implants. In the larger of the studies by Scott et al. (2016), 56 zygomatic implants were placed in 28 patients requiring nasal reconstruction, and were followed up for 1-10+ years. Only one implant failed (survival 98%) in a male patient who underwent a total extended type of nasal resection and post-operative radiotherapy. In this study, the author utilised pre-surgical digital planning to ensure the two

zygomatic implants to be placed were to be offset at 3-4mm higher than the other. This allowed better access during implant placement and facilitated better cleaning for the patient. A 3D surgical guide was produced to ensure zygomatic bone was engaged at the correct site whilst keeping the desired offset position of the implants. The two zygomatic implants were placed primarily at the time of tumour resection surgery. The authors advised preservation of the nasal bones where possible to provide a firm base for the prosthesis as well as advancement of the skin over the surgical margins to reduce tissue mobility under the final prosthesis. They allowed 6 weeks for osseointegration before loading these implants where radiotherapy was not used or waited until radiotherapy was completed before loading was undertaken. Patients wore a temporary nasal prosthesis whilst waiting for implant loading. The final silicone facial prostheses were retained using individual magnetic abutments applied to both implants. Common issues with the initial nasal prostheses were reported including shrinkage of the surrounding soft tissues during healing leading to a prominence of the fine edges of the nasal prostheses. Patients were also found to suffer rhinorrhoea at inferior margins of the prostheses. The authors recommended a maintenance protocol of replacement prosthesis every 2 years, allowing for modification of skin shade matching. Nasal secretions were managed with both medication and a flange on nasal cavity side of the prosthesis, directing secretions away from inferior margin and avoiding leakage.

Where patients have combined maxillary and facial defects, novel techniques have been reported using frameworks supported by zygomatic implants to retain both an oral as well as a facial prosthesis (Gonçalves et al., 2015; King, Abbott, Dvogsalski, & Owens, 2017; Trevisiol et al., 2016). These frameworks have attachments at the cranial (superior) and oral (inferior) surfaces to support obturators and nasal prostheses concurrently with implants being placed either horizontally or conventionally via an intra-oral approach (Figure 3).

Maxillary Rehabilitation using Zygomatic Implants

Implant survival

Data sourced from the included case series demonstrated overall good survival rates of zygomatic implants for maxillary reconstruction (Table 2). Of the included case series, the overall survival rates of oral zygomatic implants was 77-100%, with variability in survival rates found between the reporting institutions. Butterworth (Butterworth, 2019) reported the largest sample of 131 zygomatic implants with up to 10 years follow up. Of

the 131 implants placed, 9 implants were removed from 4 patients; 6 within 4 months of placement, 2 within 12 months and 1 after 3 years. Kaplan-Meier survival curves showed an estimated 94% 1-year survival and 92% 5-year survival of zygomatic implants placed in head and neck oncology patients. Boyes-Varley et al (Boyes-Varley, Howes, Davidge-Pitts, Brånemark, & McAlpine, 2007) placed 40 zygomatic and 66 conventional implants in 20 patients during primary resection surgery with a 100% survival rate for the zygomatic implants in a follow up period of 1-108 months. The lowest survival rate reported was 77% in a study to evaluate the clinical outcome of maxillary reconstruction with zygomatic implants after extensive maxillectomy (Schmidt, Pogrel, Young, & Sharma, 2004). 5 out of 22 zygomatic implants failed in 7 oncology patients during a 2-3 year follow up period. All failures occurred at stage 2 implant surgery prior to prosthetic rehabilitation.

Surgical complications following zygomatic implant placement included those related to osseointegration failure, poor placement or positioning, formation of communication between maxillary sinus and oral cavity, nasal leakage and mucosal complications. On the whole, there were relatively few complications reported in the literature in relation to these techniques. Boyes-Varley et al (Boyes-Varley et al., 2007) reported complications by number of visits which patients had attended post-operatively, but none of the following led to implant failure; Trismus was the most common surgical complication (6.8%), followed by pain (4.5%), paraesthesia (2.3%) and contracture (2.3%).

Zygomatic implant survival rate in patients who have received radiotherapy vs. no radiotherapy

The use of adjuvant radiotherapy/chemoradiotherapy is common for patients with maxillary and mid-facial malignant disease especially where there is advanced disease with locoregional spread, or where there are close surgical margins. Whilst radiotherapy fields are targeted to the diseased sites, the bony skeleton including the zygomatic bodies is often subject to irradiation and healing potential is potentially diminished.

Any surgical intervention involving irradiated bone, including dental or zygomatic implant placement can lead to compromised healing or osteoradionecrosis. However, the risk of this must be considered against gaining functional oral or nasal rehabilitation with the use of implants, since patients often have difficulty wearing conventional prostheses due to mucosal irritation, dryness or ulceration.

Landes et al (Landes et al., 2009) placed zygomatic implants on average after 18 months disease-free interval. Out of 5 patients who received pre-implant radiotherapy, two implants failed in one irradiated patient due to

chronic infection, who went on to have 4 more zygomatic implants placed around the infection site and contralaterally into iliac free flap. Schmidt et al. (2004) reported a 31% failure of zygomatic implants placed in irradiated patients where 2 implants failed in a patient who received pre-implant radiotherapy, and 3 implants failed in a post-implant radiotherapy patient. How many of the failures in these small series were caused primarily by the effects of radiotherapy is impossible to say as failure is multi-factorial and may have been related to operator inexperience at the beginning of a significant learning curve. Butterworth (Butterworth, 2019) did not specifically analyse the failure rates due to radiotherapy although 8 patients in his secondary group were irradiated before implant placement and 15 patients in the primary group were irradiated immediately post-operatively. The high survival rates reported in larger series demonstrates that successful integration can occur in irradiated patients.

Is there a difference in survival between primary and secondary placement?

In recent years there has been a developing paradigm shift towards placement of zygomatic implants at primary maxillary tumour resection surgery as a means of accelerating prosthetic rehabilitation and potentially avoiding the issues of surgery in the irradiated field (Boyes-Varley et al., 2007; Butterworth). Close working relationship between surgical and prosthodontic teams is mandatory to execute this treatment modality effectively (Vosselman et al., 2020 (in press)). Butterworth (Butterworth, 2019) assessed the differences in survival of zygomatic implants between primary and secondary placement protocols in a larger study and found 4% failure in the primary group compared to 11% failure in the secondary group. Both groups were comparable in terms of age, gender, and smoking status. The hazard ratios suggested a doubling (HR = 2.25) of risk of failure with secondary placement relative to primary placement. This evidence supports that of Boyes-Varley et al (Boyes-Varley et al., 2007) who placed a total of 40 zygomatic implants at primary ablative surgery with a survival of 100% at 4-108 months (mean 31 months).

Is there a difference in survival between immediate vs. delayed loading?

The conversation of immediate versus delayed loading of conventional dental implants has long been discussed and continues to be advocated for zygomatic implants. Oncology patients with maxillary and midfacial defects have great demands to be restored to function as soon as possible post-operatively and immediate loading may be an important means of optimising patient recovery following significant surgical

resections. The literature search revealed a variety of loading protocols and techniques including immediate, early and delayed loading (Table 4).

Time to loading periods in the included case series ranged from 72 hours to 6 months. Pellegrino et al (Pellegrino et al., 2015) loaded the zygomatic implants in 4 out of 5 patients within 72 hours and provided a definitive prosthesis within 3 months. One implant failed after 8 months of loading. Butterworth (Butterworth, 2019) loaded 27 out of 49 patients (primary placement group) within a mean time of 1.7 months and the remaining 22 patients in the secondary placement group had a delayed loading time (mean 9.3 months). Implants in the secondary (delayed loading) group had higher rates of failure (11% compared to 4%) but the secondary group was also disadvantaged by pre-treatment radiotherapy.

Other authors immediately loaded the zygomatic implants utilising other structures for support in the immediate healing period to avoid overloading recently placed implants. Boyes-Varley et al (Boyes-Varley et al., 2007) provided an immediate surgical obturator which was supported by zygomatic implants and transosseous screws in the remaining palate. A definitive cast titanium superstructure was then placed at 3 weeks post-resection and a definitive fixed-removable obturator placed within 9 weeks post-resection. This study followed up patients during a period of loading up to 96 months with 100% survival rate. Although not necessarily immediately loading the implants, Zwahlen et al (2006) (Zwahlen, Gratz, Oechslin, & Studer, 2006) suspended a surgical obturator from the zygomatic arch using wires during the osseointegration period, which lasted an average of 8 months. During this period, they also splinted the zygomatic implants with a rigid bar to avoid potentially damaging off-axis loading of the zygomatic and additional conventional implants.

The majority of studies loaded the implants after a delayed period of healing of typically 2-6 months and some provided temporary obturators during this time (Atalay, Doğanay, Saraçoğlu, Bultan, & Hafiz, 2017; Huang et al., 2014; Landes et al., 2009).

Unilateral zygomatic implants and cross-arch splinting

The conclusions from Professor Branemark's initial study (Parel et al., 2001) , recommended that effective axial loading of the implants should be accomplished by cross-arch stabilisation, using at least 4 implants, splinted together with a rigid framework, with adequate anterior-posterior spread. Whilst this is achievable in

the edentulous patient, it is not possible in patients with partial maxillary defects where high quality teeth on the non-defect side are reasonably retained. In these situations, unilateral zygomatic implant placement has been shown to be of benefit with either a single or two implants being placed on the defect side (Figure 4) (Qu, Wang, Ong, & Zhang, 2016).

Unilateral zygomatic implants have also been reported in a paediatric patient, who underwent hemimaxillectomy for myxoid spindle cell carcinoma (Dattani, Richardson, & Butterworth, 2017). Two zygomatic implants were placed on the resected side at the time of primary surgery and restored with a bar retained obturator. The implants were splinted, enabling adequate axial loading and anterior-posterior spread and were loaded after a 3 month osseointegration period.

Uses of zygomatic implants and definitive prostheses design

Clinicians have a number of prosthodontic options available to complete maxillary rehabilitation using zygomatic implants. The final prosthesis will ultimately be determined by clinical and laboratory experience, space availability in horizontal, vertical and antero-posterior planes, implant positioning, aesthetic requirements, access due to trismus and ease of retrievability. Many clinicians decided to splint the implants together with a bar or similar structure to distribute occlusal forces amongst all implants. Table 4 summarises the prosthesis types and loading protocols presented in the included case series.

Wang et al (Wang et al., 2017) compared two groups of patients: one group rehabilitated with removable prostheses supported by dental and zygomatic implants; the other group with fixed prostheses on dental implants. Of the removable group, 8 were provided magnet obturators, 4 bar overdentures, 2 locator overdentures, 2 ball overdentures and 2 were combination attachment removable prostheses. This study concluded 'no difference in oral function between patients with implant supported obturators and implant supported fixed prostheses in free vascularised flaps after a maxillectomy.' However, within the limitations of the study, it was found that patients who received removable obturator prostheses had poorer mental health than patients with fixed prostheses.

Where patients were rehabilitated with fixed-removable prostheses, authors tended to favour a milled bar to support an overdenture with a secondary casting or nylon inserts (Celakil et al., 2015; Dawood, Collier,

Darwood, & Tanner, 2015; Gonçalves et al., 2015; Hirsch, Howell, & Levine, 2009). Bars can be further modified with attachments such as Rhein attachments to aid prosthetic retention (Dattani et al., 2017).

Despite many authors favouring removable prostheses, some case studies reported the use of fixed bridgework on zygomatic implants (Boyes-Varley et al., 2007; Butterworth, 2019; Huang et al., 2014; Pellegrino et al., 2015; Wang et al., 2017), with very few complications. The main complications included screw loosening and the more problematic screw fracture.

Data on bite force and prosthesis retention can be achieved by the use of zygomatic implants insertion in hemi-maxillectomy patients (Qu et al., 2016). A control group received tooth-supported obturator prostheses with no implant support and the experimental group received prostheses with additional zygomatic implant support on the defect side. Eight of the ten test patients received 1 zygomatic implant which was restored with a magnetic abutment with the other two patients receiving 2 zygomatic implants and magnetic abutments. Results showed that although the use of a zygomatic implant did not significantly improve prosthesis retention (however patients reported subjective improvement in this), the bite force recorded at the prosthetic first molar was significantly increased after implant insertion.

Quality of life

Quality of life (QoL) data was presented in numerous formats. In general, authors found that head and neck cancer patients who received zygomatic implant prostheses had postoperative favourable speech (Huang et al., 2014; Lu, Wang, Yang, & Yan, 2013; Schmidt et al., 2004), acceptable aesthetics or facial contour (Huang et al., 2014; Schmidt et al., 2004) and adequate eating and drinking function without nasal leakage (Schmidt et al., 2004).

A common dental quality of life indicator is the Oral Health Impact Profile (OHIP-14). A low score (=0) indicates no impairment, to the highest score (=56) indicating maximal impairment. Pellegrino et al (Pellegrino et al., 2015) reported an OHIP-14 score mean of 10 points improvement between the pre-operative and 6 month post-operative assessments. Landes (Landes et al., 2009) reported a 9 year follow up study and found a worsening in OHIP-14 scores from 14 ± 6 pre-treatment to 25 ± 12 post-rehabilitation. They concluded that although a worsening in scores was observed, patients reported a high functional and

aesthetic acceptance when interviewed. This highlights the need to use quality of life indicators with caution in head and neck cancer patients, whose QoL is likely to be worsened to a large degree following cancer treatment although rehabilitation modalities can lessen that degree of debilitation.

Butterworth (Butterworth, 2019) utilised version 4 of the University of Washington-QoL scale (UW-QOL) to assess changes in QoL with zygomatic implant treatment. This questionnaire provides questions that are specific to patients with head and neck cancers and is concise yet multifactorial, allowing for sufficient detail from responses (Lowe & Rogers, 2012). Following zygomatic implant restoration, most patients (60%) were able to swallow as well as ever and none had significant problems in regard to swallowing. However, 72% recognised a change in appearance, although only one patient had a significant problem with this. With regards to the overall QoL, 72% (18) said it was “good,” “very good,” or “outstanding”.

Case report analysis

Due to the limited number of case series and the relatively early use of zygomatic implants in maxillectomy patients, case studies offer valuable information on innovative and developing techniques which could be considered for use in clinical practice. The case reports collected in the search offer information on survival, digital pathways, fixture and prostheses types and surgical techniques (Table 3).

Digital dentistry and surgery are being rapidly adopted into the standardised workflow for dental implant surgery and most implants placed today are planned and rehearsed meticulously with the use of 3D imaging, optical scanners and planning software. Surgical guides can be printed prior to surgery to enable operators to place implants in a prosthodontically driven fashion. Chen et al. (Chen, Wu, & Wang, 2011) reported a single case using a self-developed navigation system (AccuNavi) to overcome the issues of surgical instability of CT-drill guides in maxillary defects due to insufficient bone. Their computer-aided navigation system reportedly allowed real-time, interactive, intraoperative data to transfer the precise pre-operative planning to the patient in zygomatic implant placement, with less than 1mm positioning accuracy. However, their technique required significant time for set-up and treatment including the insertion of multiple fiducial markers into both the remaining hard palate as well as the fixation of a tracking device directly into the frontal region of the skull. Dawood et al (Dawood et al., 2015) described the novel development of a zygomatic implant

specifically designed to be placed from an extra-oral position through the facial skin in order to simplify placement in a patient with limited mouth opening and oral access.

Speed of prostheses delivery from the time of implant placement can be increased by an immediate fixed construction on customised zygomatic implants (Ekstrand & Hirsch, 2008). The surgery was planned pre-operatively on stereolithographic models of pre- and post-resection. A bridge was fabricated from poly(methylmethacrylate) reinforced with carbon/graphite fibres. The patient was also provided a soft silicone-lined obturator constructed from the same master cast to obturate the palatal defect. Early reconstruction was found to improve clinical outcomes, preventing contraction and the formation of scar tissue, ensuring adequate mouth opening and function. In QoL outcome measures, patients reported improved healing and functional experiences when provided with fast rehabilitation, with reduced pain and discomfort (Ekstrand & Hirsch, 2008).

Butterworth and Rogers (Butterworth & Rogers, 2017) also developed a protocol whereby rapid oral and dental rehabilitation could be provided within a few weeks of resective surgery with the advantage of immediate palatal defect closure. The zygomatic implant perforated micro-vascular soft tissue flap (ZIP flap) technique was developed, whereby zygomatic implants placed at primary surgery perforate the soft tissue reconstruction flap and are readily available to support a maxillary fixed dental prosthesis. Polythene washers were placed at the intraoral interface of the zygomatic implant/free flap to prevent flap overgrowth during initial healing period (Figure 5). This technique allows rapid return to function and restoration of appearance following low-level maxillary resection, even in cases where radiotherapy is required as an adjuvant treatment post-operatively. The reported patient exhibited very good QoL measures. This technique is a single-stage improvement on the 2-stage procedure described by Hirsch et al (Hirsch et al., 2009) where a palatomaxillary defect was initially reconstructed with radial forearm free flap with subsequent zygomatic implant placement used to support the provision of a bar-retained overdenture. Additionally, the ZIP flap technique provides a much more rapid alternative to the fixed dental rehabilitation techniques involving grafted bone such as the fibula flap even when digital technologies are employed in order to reduce treatment times (Seikaly et al., 2019). Further ongoing studies will be required to examine both these techniques in the medium and long term to enable clinicians to match the correct technique to the individual patient before them.

Conclusions

This paper has attempted to review the current evidence for the use of zygomatic implants in midface and maxillary rehabilitation of head and neck cancer patients. Although currently limited, the evidence suggests overall good survival rates for the use of zygomatic implants, however there are varied institutional results reported, most likely due to differing levels of experience with these techniques which have a distinct learning curve. The results from the larger series are extremely encouraging and confirm the predictability of these techniques even in such compromised patients.

Conflicts of interest

None to declare

References

- Atalay, B., Doğanay, Ö., Saraçoğlu, B. K., Bultan, Ö., & Hafız, G. (2017). Clinical Evaluation of Zygomatic Implant-Supported Fixed and Removable Prosthesis. *J Craniofac Surg*, 28(1), 185-189. doi:10.1097/SCS.00000000000003204
- Bowden, J. R., Flood, T. R., & Downie, I. P. (2006). Zygomatic implants for retention of nasal prostheses after rhinectomy. *Br J Oral Maxillofac Surg*, 44(1), 54-56. doi:10.1016/j.bjoms.2005.04.006
- Boyes-Varley, J. G., Howes, D. G., Davidge-Pitts, K. D., Brånemark, I., & McAlpine, J. A. (2007). A protocol for maxillary reconstruction following oncology resection using zygomatic implants. *Int J Prosthodont*, 20(5), 521-531.
- Brown, J. S., & Shaw, R. J. (2010). Reconstruction of the maxilla and midface: introducing a new classification. *Lancet Oncol*, 11(10), 1001-1008. doi:10.1016/S1470-2045(10)70113-3
- Brånemark, P. (1998). Surgery and fixture installation. *Zygomaticus Fixture Clinical Procedures. Göteborg, Sweden: Nobel Biocare., 1.*

Butterworth, C. J. (2019). Primary vs secondary zygomatic implant placement in patients with head and neck cancer-A 10-year prospective study. *Head Neck*, *41*(6), 1687-1695.

doi:10.1002/hed.25645

Butterworth, C. J., & Rogers, S. N. (2017). The zygomatic implant perforated (ZIP) flap: a new technique for combined surgical reconstruction and rapid fixed dental rehabilitation following low-level maxillectomy. *Int J Implant Dent*, *3*(1), 37. doi:10.1186/s40729-017-0100-8

Celakil, T., Ayvalioglu, D. C., Sancakli, E., Atalay, B., Doganay, O., & Kayhan, K. B. (2015).

Zygoma Implant-Supported Prosthetic Rehabilitation of a Patient After Bilateral Maxillectomy. *J Craniofac Surg*, *26*(7), e620-622. doi:10.1097/SCS.0000000000002117

Chen, X., Wu, Y., & Wang, C. (2011). Application of a surgical navigation system in the rehabilitation of maxillary defects using zygoma implants: report of one case. *Int J Oral Maxillofac Implants*, *26*(5), e29-34.

Dattani, A., Richardson, D., & Butterworth, C. J. (2017). A novel report on the use of an oncology zygomatic implant-retained maxillary obturator in a paediatric patient. *Int J Implant Dent*, *3*(1), 9. doi:10.1186/s40729-017-0073-7

Dawood, A., Collier, J., Darwood, A., & Tanner, S. (2015). The reverse zygomatic implant: a new implant for maxillofacial reconstruction. *Int J Oral Maxillofac Implants*, *30*(6), 1405-1408.

doi:10.11607/jomi.4556

Ekstrand, K., & Hirsch, J. M. (2008). Malignant tumors of the maxilla: virtual planning and real-time rehabilitation with custom-made R-zygoma fixtures and carbon-graphite fiber-reinforced polymer prosthesis. *Clin Implant Dent Relat Res*, *10*(1), 23-29. doi:10.1111/j.1708-

8208.2007.00057.x

Ethunandan, M., Downie, I., & Flood, T. (2010). Implant-retained nasal prosthesis for reconstruction of large rhinectomy defects: the Salisbury experience. *Int J Oral Maxillofac Surg*, *39*(4), 343-349. doi:10.1016/j.ijom.2010.01.003

Gonçalves, L. M., Gonçalves, T. M., Rodrigues, A. H., Lanza, M. D., do Nascimento, P. R., & Girundi, F. M. (2015). Intra- and extraoral prostheses retained by zygoma implants following resection of the upper lip and nose. *J Prosthodont*, *24*(2), 172-177. doi:10.1111/jopr.12178

- Hirsch, D. L., Howell, K. L., & Levine, J. P. (2009). A novel approach to palatomaxillary reconstruction: use of radial forearm free tissue transfer combined with zygomatic implants. *J Oral Maxillofac Surg*, 67(11), 2466-2472. doi:10.1016/j.joms.2009.04.062
- Huang, W., Wu, Y., Zou, D., Zhang, Z., Zhang, C., Sun, J., & Xu, B. (2014). Long-term results for maxillary rehabilitation with dental implants after tumor resection. *Clin Implant Dent Relat Res*, 16(2), 282-291. doi:10.1111/j.1708-8208.2012.00481.x
- King, E., Abbott, C., Dvoglanski, L., & Owens, J. (2017). Orofacial rehabilitation with zygomatic implants: CAD-CAM bar and magnets for patients with nasal cancer after rhinectomy and partial maxillectomy. *J Prosthet Dent*, 117(6), 806-810. doi:10.1016/j.prosdent.2016.09.029
- Landes, C. A., Paffrath, C., Koehler, C., Thai, V. D., Stübinger, S., Sader, R., . . . Piwowarczyk, A. (2009). Zygoma implants for midfacial prosthetic rehabilitation using telescopes: 9-year follow-up. *Int J Prosthodont*, 22(1), 20-32.
- Lowe, D., & Rogers, S. (2012). University of Washington Quality of Life Questionnaire (UW-QOL v4) Guidance for scoring and presentation.
- Lu, Y., Wang, S., Yang, F., & Yan, Q. H. (2013). Clinical effectiveness and influential factors of maxillary rehabilitation with zygomatic implant following tumor resection. *Saudi Med J*, 34(8), 848-853.
- Okay, D. J., Genden, E., Buchbinder, D., & Urken, M. (2001). Prosthodontic guidelines for surgical reconstruction of the maxilla: a classification system of defects. *J Prosthet Dent*, 86(4), 352-363. doi:10.1067/mpr.2001.119524
- Parel, S. M., Brånemark, P. I., Ohnneil, L. O., & Svensson, B. (2001). Remote implant anchorage for the rehabilitation of maxillary defects. *J Prosthet Dent*, 86(4), 377-381. doi:10.1067/mpr.2001.118874
- Pellegrino, G., Tarsitano, A., Basile, F., Pizzigallo, A., & Marchetti, C. (2015). Computer-Aided Rehabilitation of Maxillary Oncological Defects Using Zygomatic Implants: A Defect-Based Classification. *J Oral Maxillofac Surg*, 73(12), 2446.e2441-2446.e2411. doi:10.1016/j.joms.2015.08.020

- Qu, X. Z., Wang, M. Y., Ong, H. S., & Zhang, C. P. (2016). Post-operative hemimaxillectomy rehabilitation using prostheses supported by zygoma implants and remaining natural teeth. *Clinics (Sao Paulo)*, *71*(10), 575-579. doi:10.6061/clinics/2016(10)04
- Schmidt, B. L., Pogrel, M. A., Young, C. W., & Sharma, A. (2004). Reconstruction of extensive maxillary defects using zygomatic implants. *J Oral Maxillofac Surg*, *62*(9 Suppl 2), 82-89. doi:10.1016/j.joms.2004.06.027
- Scott, N., Kittur, M. A., Evans, P. L., Dovgalski, L., & Hodder, S. C. (2016). The use of zygomatic implants for the retention of nasal prosthesis following rhinectomy: the Morriston experience. *Int J Oral Maxillofac Surg*, *45*(8), 1044-1048. doi:10.1016/j.ijom.2016.01.020
- Seikaly, H., Idris, S., Chuka, R., Jeffery, C., Dzioba, A., Makki, F., . . . Wolfaardt, J. (2019). The Alberta Reconstructive Technique: An Occlusion-Driven and Digitally Based Jaw Reconstruction. *Laryngoscope*, *129 Suppl 4*, S1-S14. doi:10.1002/lary.28064
- Trevisiol, L., Procacci, P., D'Agostino, A., Ferrari, F., De Santis, D., & Nocini, P. F. (2016). Rehabilitation of a complex midfacial defect by means of a zygoma-implant-supported prosthesis and nasal epithesis: a novel technique. *Int J Implant Dent*, *2*(1), 7. doi:10.1186/s40729-016-0043-5
- Vosselman, N., Alberga, J., Witjes, M. H., Raghoobar, R. M., Reintsema, H., Vissink, A., & Korfage, A. (2020 (in press)). Prosthodontic rehabilitation of head and neck cancer patients: challenges and new developments. . *Oral Diseases*.
- Wang, F., Huang, W., Zhang, C., Sun, J., Qu, X., & Wu, Y. (2017). Functional outcome and quality of life after a maxillectomy: a comparison between an implant supported obturator and implant supported fixed prostheses in a free vascularized flap. *Clin Oral Implants Res*, *28*(2), 137-143. doi:10.1111/clr.12771
- Zwahlen, R., Gratz, K., Oechslin, C., & Studer, S. (2006). Survival Rate of Zygomatic Implants in Atrophic or Partially Resected Maxillae Prior to Functional Loading: A Retrospective Clinical Report *The International Journal of Oral & Maxillofacial Implants*, *21*, 413-420.

Table legends

Table 1: PICOS criteria used for literature review

Table 2: Summary of included case series (maxilla and midfacial rehabilitation), reported survival rates and surgical complications

Table 3: Summary of included care reports

Table 4: Maxilla and mid-facial rehabilitation case series - loading protocols, prosthesis types and prosthodontic complications

Figures

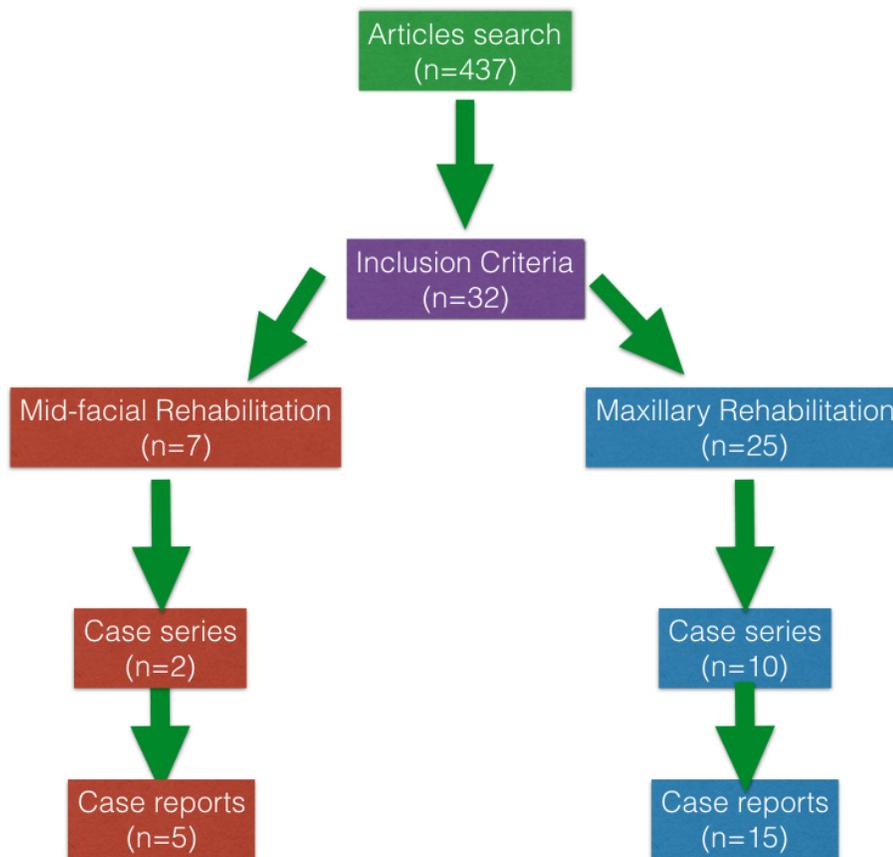

Figure 1 – literature review process



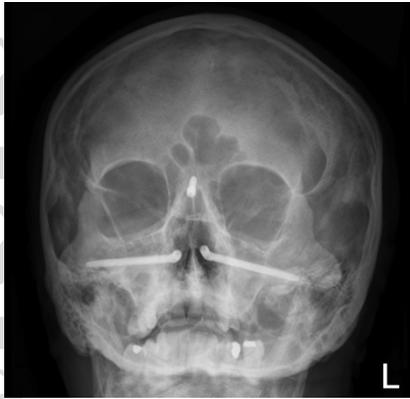

Figure 2

Posterior-anterior skull radiograph demonstrating the horizontal positioning of two zygomatic implants to provide support for a nasal prosthesis in a patient following rhinectomy.

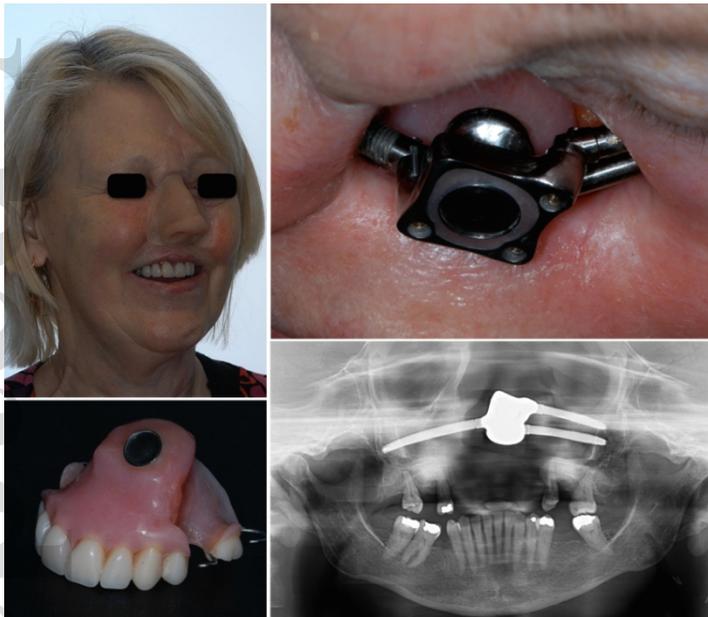

Figure 3

A combined maxillary & mid-facial defect utilising horizontal zygomatic implant supported bar magnet to provide retention for both oral and facial prostheses.

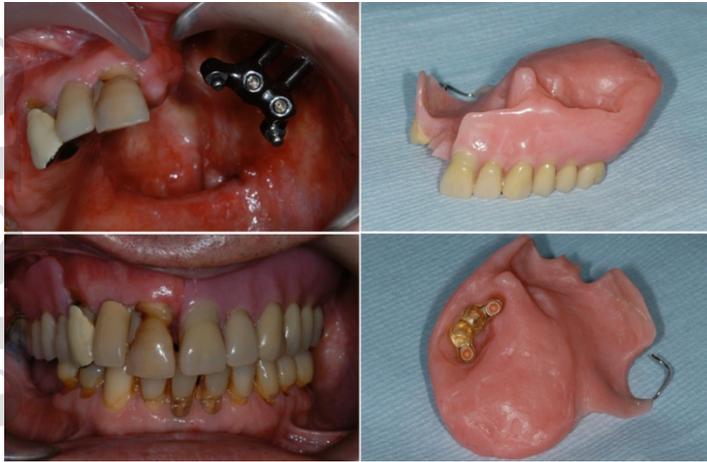

Figure 4

Unilaterally splinted zygomatic implants used to support a maxillary obturator

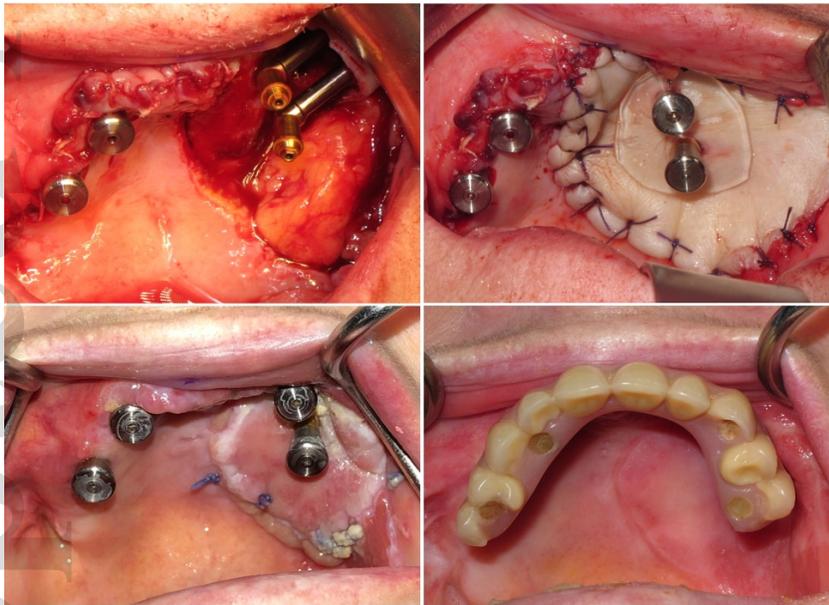

Figure 5

Maxillary ZIP flap technique (30) providing a microvascular flap closure of the left maxilla with zygomatic implant abutments perforating the flap at time of surgery and subsequent fixed dental restoration.

Column1	Column2
Population	Head and neck oncology patients
Intervention	Zygomatic implant placement
Control	No control
Outcomes	Survival, implant/prosthetic complications, quality of life
Study designs	RCTs, cohort, cross-sectional, case-control, case series, case reports

Table 1: PICOS criteria used for literature review

Author	Study type	Number of oncology patients receiving zygomatic implants	Number of zygomatic implants placed in oncology patients	Follow up period (months)	Fixture type	Overall survival rates of zygomatic implants	% incidence zygomatic implant failure in radiotherapy treated patients	% failures of implants placed at primary surgery	% failures of implants placed at secondary surgery	Reported surgical complications
Maxilla Case Series										
Butterworth (2019)	Prospective case series	49	131	2 - 110	Zygomatic (73/131) and zygomatic-oncology (58/131)	93%	Not stated	4% (n= 3/75)	11% (n=6/56)	No complications in primary placement group. Secondary group: early skin infections (n=2), delayed chronic infections (n=2)
Atalay et al (2017)	Retrospective case series	6	32	6 - 36	Zygomatic	100%	0%	Timing of placement not indicated	Timing of placement not indicated	Peri implant mucositis (9.3%)
Pellegrino et al (2015)	Prospective case series	4	13	10-29	Zygomatic; zygomatic-oncology via skin flaps	93%	Not stated	Not stated (n=1 placed at primary surgery)	Not stated (n=3 placed at secondary surgery)	No incidents of peri-implantitis or local inflammation occurred during follow up period
Huang et al (2014)	Retrospective case series	5	9	0-125	Zygomatic	89%	RT patients excluded	Timing of placement not indicated	Timing of placement not indicated	1/9 implants peri implant infection, 1/5 patients flap dehiscence
Wang et al (2013)	Retrospective case series	15	24	Unknown	Zygomatic	100%	0%	Not stated (n = 5 placed at primary surgery)	Not stated	One zygomatic implant poor placement, not used in prosthesis
Boyes-Varley et al (2007)	Retrospective case series	20	40	4-108	Zygomatic and zygomatic-oncology	100%	0%	0% (n = 40)	-	Trismus (6.8%), pain (4.5%), paraesthesia (2.3%), contracture (2.3%). Recorded by number of visits
Zwahlen et al (2006)	Retrospective case series	5	9	6	Zygomatic	100%	Not stated	Timing of placement not indicated	Timing of placement not indicated	5.9% post-operative complications – led to loss of both zygomatic implants in one patient- bilateral sinusitis
Landes (2005)	Retrospective case series	10	28	13-102	Zygomatic	89%	18%	100% (n=1)	7% (n=2)	Chronic zygomatic implants infection = 11% (includes oncology, CLP & AI patients)
Schmidt et al (2004)	Retrospective case series	7	22	24-36 with prosthesis	Zygomatic	77%	31%	50% (n=2)	12.5% (n=5)	No surgical complications encountered
Parel et al (2001)	Retrospective case series	24	up to 59	Up to 144	Zygomatic	100%	Unknown	Timing of placement not indicated	Timing of placement not indicated	None reported
Midface Case Series										
Scott et al (2016)	Retrospective case series	28	56	12-120+	Zygomatic	98%	8%	2%	All placed at primary surgery	No surgical complications encountered
Ethunandan et al (2010)	Retrospective case series	5	8	4-108	Zygomatic	87%	Not specified	13%	All placed at primary surgery	Two-stage procedure of uncovering implants was associated with higher frequency of failure vs. one-stage. All failures occurred in patients who had received pre-operative radiotherapy

Table 2: Summary of included case series (maxilla and midfacial rehabilitation), reported survival rates and surgical complications

Author	Number of oncology patients receiving zygomatic implants	Number of zygomatic implants placed	Follow up period	Placement timing	Loading timing	Prosthesis	Failures	Comments
Maxilla Case Reports								
Binon (2017)	1	2	5 years	Secondary	> 6 months	Titanium bar with fixed bridge, additional attachment for mid-palatal obturator component		Hybrid prosthesis design- fixed bridge with removable component to occlude palatal defect
Butterworth and Rogers (2017)	1	4	18 months	Primary	4 weeks	Fixed bridge		Zygomatic implant perforated flap (ZIP). Primary implant placement and soft tissue reconstruction flap for low level maxillary defects
Dattani et al (2017)	1	2	2 years	Primary	4 months	Bar overdenture, Rhein attachments		Unilateral zygomatic implant placement to support obturator in a paediatric patient. No deleterious effect on craniofacial growth
Salvatori et al (2017)	3	5	Not specified	Primary	> 3 months	Fixed bridges	1 patient experienced suture dehiscence managed conservatively	Low level alveolectomy cases x 2 closed with buccal fat pad plus 1 partial maxillectomy closed with temporalis flap. Zygomatic implants placed at primary surgery and exposed 3 months later.
Ozaki et al (2016)	1	2	18 month post implant placement	Secondary	6 months	Magnet obturator		Sub-total low level maxillectomy with individual magnet abutments to support a removable obturator
Fernandes et al (2016)	1	4	6 months	Secondary	3 Days	Modified implant-supported interim obturator and nasal prosthesis	4 implants failed at 4 weeks - failure to osseointegrate	Maxillectomy, rhinectomy, upper lip and cheek resection. Large titanium midfacial prosthesis constructed as an alternative when initial zygomatic implants failed.
Dawood et al (2015)	1	1	2 years	Secondary	Not specified	Milled bar and overdenture		Report of a custom designed Zygomatic implant which could be placed via an extra oral approach.
Celakil et al (2015)	1	2	1 year	Secondary	Not Specified	Milled bar and overdenture/ obturator		Sub-total maxillectomy with 2 Zygomatic implants, a CAD/CAM milled bar to support an obturator prosthesis
D'Agostino et al (2013)	1	3	1 year	Secondary	9 months	Custom abutments, overdenture		Sub-total bilateral maxillectomy supported with 3 zygomatic implants and individual custom made retentive abutments
Pia et al (2012)	1	2	12 months	Secondary	2 weeks	Bar retained overdenture		Previous obturator patient treated with initial temporalis flap defect closure and Zygomatic implant placement 6 months later.
Shirota et al (2011)	1	4	2 years	Secondary	6 months	Milled bar and overdenture		Sub-total maxillectomy with 4 zygomatic implants and 2 dental implants into tuberosities. Bilateral splinted bars to retain obturator
O'Connell et al (2011)	1	3	18 months	Secondary	Not specified	Bar overdenture	1 failed before prosthesis, prosthesis therefore loaded on remaining 2 implants	Sub-total maxillectomy with 2 zygomatic implants supporting a bar-retained obturator
Hirsch et al (2009)	2	4	Not specified	Secondary	6 months	1 bar overdenture, 1 partial overdenture		Novel approach to palatamaxillary reconstruction using a combination of radial forearm free flap transfer and secondary zygomatic implant placement
Ekstrand and Hirsch (2008)	1	2	Not specified	Secondary	6 months	Fixed bridge and separate silicone obturator prosthesis used		Introduced virtually-planned custom-made 'R-zygoma' fixtures 20mm length in a partial maxillectomy case. One placed horizontally into the anterior hard palate superior to the apices of the teeth and one into the zygomatic stump
Hu et al (2007)	1	1	12 months	Primary	6 months	Fixed bridge		Left hem-maxillectomy reconstructed with Vascularised iliac crest flap which was anchored with a single zygomatic implant
Midface Case Reports								
King et al (2017)	3	6	Not specified	Primary	Loaded after soft tissue healing	Nasal and obturator via magnet	1 fractured nasal bar	Rhinectomy and partial maxillectomy patients with insertion of horizontal zygomatic implants restored with Custom-milled bar-magnet used to retain both the maxillary obturator and nasal prostheses
Trevisiol et al (2016)	1	4	Not specified	Secondary	4 weeks	Custom made oronasal bar, ball abutments in nasal aspect of prosthesis		Zygomatic implant supported full-arch maxillary bar extends through oronasal communication to provide nasal epithesis anchorage. Zygomatic implants placed conventionally intra-orally
Goncalves et al (2015)	1	4	6 years	Secondary	> 6 months	Milled bar, denture, nasal prosthesis	1 out of 4 implants failed	Large mid-facial resection managed with separate oral and nasal prostheses. Single titanium framework with Locator attachments to retain both prostheses.
Walivaara et al (2010)	1	2	Not specified	Secondary	5 months	Magnet retained nasal prosthesis		Accurate horizontal zygomatic implant placement aided by computer designed and fabricated facial surgical guide with minimal access flaps
Bowden et al (2006)	2	4	2 years	Secondary	Delayed - 4 months	Magnet retained nasal prosthesis		Zygomatic implants placed horizontally from piriform fossa to zygoma to retain nasal prosthesis after failure of nasal floor implants

Table 3: Summary of included care reports

Author	Type of loading	Average time to loading	Prosthesis type	Prosthetic complications
Maxilla Case Series				
Butterworth (2019)	Primary placement group early loading; secondary placement group delayed loading	Early 1.7 months; delayed 9.3 months	11 fixed bridges, 20 obturators, 5 overdentures, 15 facial prostheses	Small number of patients experienced screw loosening, screw fracture. 1 significant prosthodontic maintenance (where two zygomatic implants supported obturator opposed against natural dentition)
Agbara et al (2017)	Delayed	Not stated	Obturators	Not stated
Atalay et al (2017)	Delayed	2 months	Obturators	1 fractured abutment screw at 5 months
Pellegrino et al (2015)	Mostly immediate loading	Within 72 hours; definitive prosthesis 3 months	Fixed bridges	No complications reported
Huang et al (2014)	Delayed	3 months	4 fixed bridges, 1 obturators	Screw loosening- number of zygomatic implants affected unknown
Wang et al (2013)	Not stated	Not stated	Obturators	1 implant poor placement and not used in prosthetic loading
Boyes-Varley et al (2007)	Immediate surgical obturator; definitive cast titanium superstructure at 3 weeks	3 weeks	2 fixed bridges, 18 obturators	Speech (38.6%), nose leakage (11.4%), food leakage (9.1%), screw loosening (9.1%), prosthesis mobility (6.8%), prosthesis fracture (6.8%), screw fracture (2.3%) – by number of visits
Zwahlen et al (2006)	Delayed	8 months	Obturators	Not stated
Landes (2005)	Delayed	6 months	Obturators/overdentures	1 zygomatic implant failed due to being overloaded. Tendency for shorter implants to be prone to recurrent infection with pocketing and local infection
Schmidt et al (2004)	Not stated	Not stated	Obturators	Not stated
Parel et al (2001)	Delayed	5-6 months	Not stated	Not stated
Midface Case Series				
Scott et al (2016)	Delayed	6 weeks post-operatively or after radiotherapy (interim temporary prosthesis worn)	Facial prostheses	Soft tissue shrinkage around prosthesis resulting in prominence, rhinorrhoea at the prosthesis inferior margin
Ethunandan et al (2010)	Delayed	5.7 months (range 1 week to 18 months)	Facial prostheses	Increased rate of failure with bars (33%) vs magnet-retained (9%) prostheses

Table 4: Maxilla and mid-facial rehabilitation case series - loading protocols, prosthesis types and prosthodontic complications