

In Practice

Diagnosis and management of the itchy horse

Journal:	<i>In Practice</i>
Manuscript ID	INPRACT.2018.100689.R1
Article Type:	Clinical
Date Submitted by the Author:	n/a
Complete List of Authors:	Curnow, Ben; University of Liverpool School of Veterinary Science
Keywords:	Dermatology, Pruritus, Equine, Ectoparasites, Allergy, Treatment

SCHOLARONE™
Manuscripts

Diagnosis and management of the itchy horse

Out in the field, it can be particularly challenging to work up a case of the itchy horse. The history can be vague, the patient is large with a dense coat, and the microscope is located back at the practice. Management can also cause frustration for both the clinician and the client, with tasks that may be manageable for a dog and cat proving impractical in ponies and horses. The aim of this article is to outline some of the common causes of pruritus in horses, how to get an accurate diagnosis, and how to effectively treat them.

Introduction

Although the definition of pruritus has been stated as the ‘unpleasant sensation that triggers a desire to scratch’ (Ikoma et al, 2006), scratching is not necessarily a clinical sign readily displayed by horses that are pruritic. They are far more likely to bite, rub, or chew at sites that are itchy, and these signs are considered indicative of pruritus in equine medicine. The presentation of pruritus in horses is highly distressing to owners. Not only can the horse inflict a significant degree of self-trauma, but paddock fencing, field shelters, and even expensive rugs will not go unharmed in a horse’s attempt to resolve a persistent itch. Home therapies are numerous, and it is rare that clinicians are not presented with a patient that has not already been bathed in shampoo or cream that may or may not have ingredients stated on the bottle. Therefore, a good history is paramount, followed by a suitable clinical examination and sampling. Most dermatological samples obtained from a primary visit can be interpreted in-house for a very limited cost. All that is required is a decent microscope, slides, and paraffin oil.

History

A thorough history should be acquired when dealing with a pruritic case. Signalment of a case is obviously important (age, breed, sex, etc), but much of what needs to be acquired can be ascertained from six questions (White, 2015):

- Check that the horse is pruritic. Pruritus often presents with chewing/biting, stamping, or rubbing. This can be focal or generalised in distribution, with many secondary skin changes appearing from self-inflicted trauma.
- How did the problem present and how has it changed?
- How has the owner treated the horse, and what effect has this had? This is especially important, as owners will have inevitably applied something to the skin, whether ingredients are stated on the bottle, or not.
- What is the horse's normal routine and environment? It is also important to gauge whether or not the horse has contact with other horses, and if any other in-contacts (horses/humans) are affected regarding contagion.
- What is the horse's diet (including turnout pasture)?
- Is there a seasonality to the horse's pruritus, or any potential triggers?

Physical Examination

A general examination of the horse is vital. This could reveal indicators of another cause for dermatological disease and pruritus, such as pars pituitary intermedia dysfunction (PPID), pemphigus foliaceus, or liver disease (Knottenbelt, 2012). It is important to move the horse into a well-lit area for dermatological examination, not only to identify any possible ectoparasites, but to characterise the lesions and clinical pattern of the case presentation.

It is imperative to discern whether the pruritus is generalised or focused to a particular bodily region. This can significantly affect the likelihood of certain differential diagnoses (Figure 1).

What samples to take?

Infectious dermatoses: Suspicion of parasitic cause for pruritus in equine species is of high priority, and sampling is relatively straight forward. Equipment required for sampling is listed in Box 1. Samples that should be taken upon an initial consultation are as follows:

- **Coat brushings:** Brush the coat using a stiff brush. The author prefers the use of a denture tooth brush, and a clear petri-dish for collection of extracted material. Follow this exercise by clipping the area brushed and repeating the brushing process. This can help to readily capture mites and lice hiding deeper beneath heavily coated/feathered areas (Bergvall, 2005).
- **Hair plucks:** These can be used for identification of louse eggs (Bergvall, 2005). Should dermatophytosis be suspected, peripheral lesion hair plucks can be submitted for rapid dermatophyte qPCR, or fungal culture as a gold standard. These should be stored in a sterile bottle or paper envelope for transport.
- **Tape strips:** Acetate tape strips can be applied to pruritic areas for use in identifying mites and lice. In cases of tail head/rump pruritus, it is imperative to sample the perianal area with scotch tape to identify *Oxyuris equi* eggs (Reinemeyer & Nielsen, 2014).
- **Cytology:** Exudative lesions can readily be sampled by impression smear onto a microscope slide or acetate tape, and cytology of the impression viewed by Wright-

72 Giemsa (Diff-Quik) stain. This technique is particularly useful in gaining a rapid
73 diagnosis of pyoderma.

Box 1: A consolidated list of items that are useful for dermatological investigations.

- Sellotape
- Scissors
- Microscopy Slides
- Paraffin Oil + Pipette
- Scalpel Blades
- Artery Forceps
- Denture Toothbrush
- Petri-dish
- Local Anaesthetic
- Biopsy Punch (6-8mm)
- Microbiological Swabs
- Sampling Pots



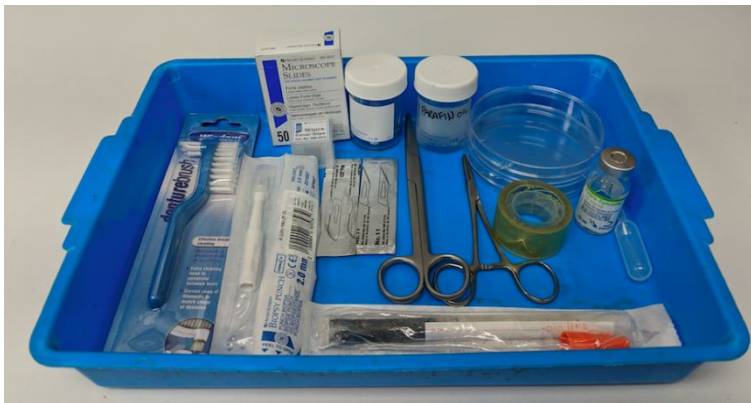

77 Should these samples not produce a significant diagnosis, the second consultation should
78
79 involve the collection of **skin scrapings** and possible **punch biopsy**, depending on the clinical
80 picture. Superficial scrapes can be used to identify parasites such as *Chorioptes spp* (Figure
81 2) and *Trombicula autumnalis*. Deeper scrapings can be used for identification of burrowing
82 mites, such as *Demodex spp*, which could be suspected in PPID or systemically compromised
83

patients (Bergvall, 2005) (Knottenbelt, 2012), but are exceptionally rare in the equine patient. If no parasites can be identified, it is still justified to treat for parasitic causes prior to investigation of other pruritic diseases (Figure 3). Tissue culture can be performed from punch biopsy should dermatophilosis be suspected. Multiple punch biopsies (at least 12) should be taken following cytological indication if an attempt to diagnose pemphigus foliaceus is to be made (Vandenabeele et al, 2004). This will normally present with crusting and possible pruritus. Other rare causes of pruritus, such as hepatocutaneous syndrome or paraneoplastic pruritus (Figure 4), require further blood work to aid in diagnosis, and even possible rectal palpation and abdominal ultrasonography.

The most common parasitic and infectious aetiologies are outlined below (Table 1), along with their appropriate treatments (Table 2).

Infectious	Immunological	Miscellaneous
Lice: <i>Haematopinus asini</i> , <i>Damalinia equi</i>	Atopic Dermatitis	Drug reaction
Mites: <i>Chorioptes spp</i> , <i>Sarcoptes scabiei</i> , <i>Trombicula autumnalis</i> , <i>Dermanyssus gallinae</i>	<i>Culicoides</i> hypersensitivity	Hepatic dysfunction
Biting flies and insects	Contact hypersensitivity	Multisystemic eosinophilic epitheliotropic syndrome
Fungal: Dermatophilosis, <i>Malassezia dermatitis</i>	Food allergy	Paraneoplastic pruritus
Bacteria: Dermatophytosis, pyoderma, <i>Staphylococcal</i> folliculitis		
Endoparasite: <i>Oxyuris equi</i>		

Table 1: Differential diagnosis for equine pruritus.

100 **Infectious Dermatoses**

101

102 *Pediculosis*: Both *Damalinia equi* (Figure 5) and *Haematopinus asini* are host specific

103 obligate parasites, but are able to survive for a number of weeks in rugs and bedding. They

104 are always spread by contact, and asymptomatic carriers exist. Due to the inability of lice to

105 reproduce above 39°C, the incidence of pediculosis is much higher during the autumn and

106 winter months. Young and geriatric animals are most often affected, likely due to the winter

107 haircoat that is often not clipped in these animals. Topical treatment is recommended, but

108 coat clipping is advisable to ensure penetration of insecticidal agents to the skin.

109

110 *Chorioptic mange*: *Chorioptes bovis* (feather mites) complete their life cycle on the host

111 during a 3 week period but can survive in the environment for approximately 70 days,

112 allowing for a significant degree of re-infestation if the environment is not treated. The

113 limbs of the horse are predominantly affected, and sampling for mites is most easily

114 achieved when the hair of the limb is short/clipped; long feathers inhibit capture of the

115 mites by superficial brushing. Crusting and alopecia as a result of self-trauma is very

116 common (Figure 6). Despite the classic presentation, sampling can sometimes prove

117 unrewarding, which has led to suspicion on the authors part that some horses carry a

118 degree of hypersensitivity to these mites, accounting for the excessive pruritic reaction, yet

119 apparent low burden of mites.

120

121 *Trombiculidiasis*: Trombiculid adults and nymphs are free living, and normally found in areas

122 based on chalky soil. Infestations tend to occur during the late summer and early autumn,

123 with larvae and nymphs identified in the serous ooze from pruritic lesions. However, due to
124 their short feeding period on the host, locating larvae and adults can prove difficult.
125
126 *Oxyuris equi*: Female pinworms reside in the dorsal colon as adults, but deposit large
127 numbers of eggs within the perianal region in what appears to be a suicidal event
128 (Reinemeyer & Nielsen, 2014). The eggs are deposited using a highly proteinaceous fluid.
129 This has been hypothesised to cause direct irritation to the skin, or possible immunogenic
130 reaction. What is apparent is that some individuals do not display tail rubbing behaviour
131 despite harbouring a pinworm burden. The identification of eggs on tape impression, or
132 dead adults and proteinaceous material at the perianal region is indicative of infection, but it
133 is not uncommon for owners to scupper this stage of investigation by washing the area prior
134 to examination. Treatment is directed towards appropriate anthelmintic control, targeting
135 egg laying adults. However, no anthelmintic product is currently recognised as specific for
136 treatment of *Oxyuris equi*. As such, choosing an effective wormer can prove difficult,
137 especially considering the continued threat of anthelmintic resistance. Oral administration is
138 usually sufficient, but some clinicians advocate rectal administration of macrocyclic lactones
139 or pyrantel embonate in an attempt to closer target egg laying adults.
140 The topic of anthelmintic resistance is unavoidable with regards to pruritus in the horse.
141
142 Although the majority of therapies for ectoparasites in the horse are topical, there has been
143 a recent trend towards systemic application of macrocyclic lactones for a fast, albeit short-
144 lived, treatment option. Not only is this product unlicensed for use in equine species, but its
145 effect on intestinal helminths at the recommended subcutaneous dose is not well

completely unknown. It also allows for owners minimise their efforts towards prevention of the problem recurring.

Condition	Drug	Product	Protocol
Pediculosis & Trombiculidiasis	5% w/v Cypermethrin (cis:trans 50:50)	Deosect (Zoetis)	Apply to horse as a spray thoroughly twice, two weeks apart.
	0.08% v/v Piperonyl butoxide 0.04 w/v pyrethrum extract	Dermoline Shampoo for Horses (Day Son and Hewitt)	Bath the horse thoroughly twice, two weeks apart. Leave applied for 20 minutes before rinsing.
Chorioptic mange	1% Selenium Sulphide	Head and Shoulders Clinically Proven Solutions (P&G)	Bath affected arease thoroughly once a week for 4 weeks. Leave applied for 20 minutes before rinsing.
	0.25% w/v Fipronil	Frontline Spray (Boehinger Ingleheim)	Apply generously to clipped limbs, until skin soaked. Wash limbs in shampoo prior to application.
	10mg/ml Doramectin	Dectomax (Elanco)	2 subcutaneous injections at 0.3mg/Kg, two weeks apart
	5% Lime Sulphur Solution	LimePlus Dip (Dechra)	Wash limbs in shampoo prior to application of dip. 50ml diluted in 1 litre of water, applied to the affected region. Do not rinse.
Culicoides hypersensitivity	25% Benzyl benzoate	Killitch (Car & Day & Martin)	Pour on over mane and tail head and work in.
	4% w/v Permethrin (cis:trans 80:20)	Switch (Day Son & Hewitt)	Pour on over mane and tail head and work in.

Table 2: Common medical therapies used for ectoparasite control.

1
2
3 150
4
5
6 151 Parasitic causes of pruritus are often contagious, and decontamination of stabling facilities
7
8 152 is of utmost importance. Clearing bedding and washing down floors and walls with a
9
10 153 commercial bleach product is usually sufficient. The frustrating treatment point is in-contact
11
12
13 154 animals, and their associated stabling, which is often adjacent to that of the treated animal.
14
15 155 Many animals may be asymptomatic carriers, especially with regards to chorioptic mites,
16
17
18 156 and pinworm. As such, it is advisable to check in-contact animals and to advise control in an
19
20 157 appropriate and sympathetic manner.
21
22
23 158
24
25 159 *Pyoderma and Dermatophytosis*: Skin infections involving bacteria or fungi are very variable
26
27
28 160 in their pruritic level, and can present as more painful than itchy. However, bacterial
29
30 161 infections can often be secondary to trauma following pruritus (Figure 7), and *Malassezia*
31
32
33 162 overgrowth in the intermammary region of mares has been reported to be intensely
34
35 163 pruritic. These cases result in tail rubbing and irritation of the abdomen (White et al, 2006).
36
37 164 Identification of infectious microorganisms relies on cytology for basic diagnosis, which can
38
39
40 165 then lead to topical therapy. Deep fungal infections require a biopsy culture for
41
42 166 confirmation of diagnosis.
43
44
45 167
46
47 168 Although systemic antimicrobials can be efficacious in pyoderma cases, they can be
48
49
50 169 associated with adverse events, and increased costs of treatment. An added concern is that
51
52 170 of antimicrobial resistance following their systemic use. As such, the use of topical agents
53
54
55 171 for the treatment of superficial bacterial infections is preferable. A plethora of products are
56
57 172 available, although with limited evidence for their efficacy. However, review of the use of
58
59
60

chlorhexidine, benzoyl peroxide, sodium hypochlorite, and silver sulfadiazine in small animal practice can be easily translated into equine practice (Mueller et al., 2012) (Table 3).

Table 3: Commonly used topical antimicrobial agents.

Drug	Product	Product
Chlorhexidine gluconate, Miconazole nitrate	Malaseb (Dechra)	Wet the area thoroughly. Massage into affected region, and leave to stand for 10 minutes before rinsing. Apply twice a week for 4 weeks.
Benzoyl peroxide	Paxutol (Virbac)	Bathe area for 5 minutes, followed by 10 minutes of contact time prior to washing through. Apply twice a week for 4 weeks.
Sodium hypochlorite	Vetericyn Spray (Innovacyn)	Spray onto affected region once a day until lesion resolves.
Silver sulfadiazine	Flamzine cream (Smith and Nephew)	Apply cream to affected region twice a day. Activity can be enhanced through application following treatment with chlorhexidine or benzoyl peroxide.

The treatment of fungal infections in horses can vary. Superficial dermatophytosis is usually self-limiting, but topical treatment is often pursued to help hasten recovery from this highly contagious condition. Topical 2% enilconazole (Imaverol; Elanco) is the most popular solution, but chlorhexidine gluconate and miconazole nitrate (Malaseb; Dechra) at 2-4% can also be considered effective. Treatment of deep mycosis is more frustrating, and the use of systemic antifungals is both lacking in evidence and expensive. Griseofulvin (5–10 mg/kg or 100 mg/kg by mouth every 24 hours) is occasionally used.

1
2
3
4
5
6
7
8
9
10
11
12
13
14
15
16
17
18
19
20
21
22
23
24
25
26
27
28
29
30
31
32
33
34
35
36
37
38
39
40
41
42
43
44
45
46
47
48
49
50
51
52
53
54
55
56
57
58
59
60

185

186 **Allergenic Dermatoses**

187 Despite the high prevalence of *Culicoides* hypersensitivity within the equine population

188 (which is often diagnosed on clinical signs alone) (Figure 8), other cutaneous manifestations

189 of hypersensitivities are relatively rare. Pruritus and urticaria are the common clinical

190 presentations of both equine food allergy and equine atopy. To distinguish between the

191 two, horses can be fed a novel exclusion diet to aid in the diagnosis of feed allergy. This can

192 be made up of 5-10Kg of Lucerne nuts per day for 4-6 weeks. Many horses in the United

193 Kingdom have not been exposed to Timothy hay, which is a suitable alternative to Lucerne

194 nuts. Should the pruritus resolve, re-challenge introduction of previous feeds can be

195 performed to identify the offending substance. Diagnosis by serology and intradermal tests

196 are not well established for *Culicoides* hypersensitivity (Schaffartzik et al, 2012) and most

197 serological reactions are considered to have poor reproducibility, failing to correlate with

198 Intradermal Allergen Test (IDAT) (Figure 9). False-positive reactions are also considered

199 common.

200 If pruritus persists despite performance of a food exclusion trial, then a diagnosis of equine

201 atopy can be made. This can be seasonal or non-seasonal in appearance, depending on the

202 allergens involved. Management of these cases can be divided into four broad categories:

203

204 *Allergen avoidance:* The most effective means of controlling an allergen, is to eliminate the

205 causal factor. This is more easily said than done, and identifying allergens associated with

206 atopy in horses is notoriously variable. The gold standard form of testing is the IDAT, and is

most commonly performed by referral dermatologists. Storage mites, moulds, danders, and pollens are considered the most important allergens to procure a reaction. However, a reaction to wool indicates to an owner that removal of their pet sheep from the premises would be advisable. Appropriate use of light weight wrap-rugs (Boett) can provide a suitable barrier to biting flies and *Culicoides* midges, especially when peak flight times during the twilight hours cannot be avoided. Any clothing utilised should be washed once a week at 60°C to remove potential build-up of dust mite allergens. This is often onerous and time consuming for owners. Washing the horse once a week in shampoo is a suitable compromise, as it has other therapeutic benefits, as well as removing the allergens from the horse's skin.

Barrier function: Attempts to minimise trans-epidermal water loss in canine species is achieved through the use of topical shampoos containing linoleic acid, such as Allermyl (Virbac) or Coatex (VetPlus). Cooler seasons can inhibit owners from performing this. Dietary supplementation with essential fatty acids can also be attempted, and some success has been noted with supplements such as Flaxseed/Linseed oil. This supplement has one of the highest natural sources of alpha-linoleic acid, and can easily be introduced to the diet gradually.

Allergen-specific immunotherapy (ASIT): Identification of causal antigens by IDAT is beneficial for the formulation of ASIT. Although very few blinded control trials exist to justify its use in horses, recent retrospective studies suggest some benefit to its use as an adjunctive therapy in allergic horses (Leoffler et al., 2018). ASIT is usually given by intradermal injection. No matter the protocol used, and the increment increase in dose, a

1
2
3 231 minimum of 12 months should be allowed to evaluate whether the treatment has been
4
5
6 232 effective so as to avoid seasonal variation in allergen load. ASIT is also known to take up to 9
7
8 233 months to have a significant effect. Unfortunately, its use for *Culicoides* hypersensitivity has
9
10 234 shown minimal benefit, nominally due to the lack of specificity regarding which *Culicoides*
11
12 235 proteins are responsible for the hypersensitivity reaction, and the concentration of the
13
14 236 proteins achieved in ASIT.
15
16
17 237 There is one published report regarding the use of a *Trichophyton spp.* vaccine (Insol
18
19 238 Dermatophyton; Boehringer Ingelheim) to aid in minimising clinical signs of *Culicoides*
20
21 239 hypersensitivity (Gehlen et al., 2016). Although the results were not significant, there is
22
23 240 certainly potential basis for the vaccine constituents encouraging an immunomodulatory
24
25 241 shift.
26
27
28
29
30
31 242 *Anti-inflammatory drug therapy:* Pharmacotherapy of skin allergies is applied in the majority
32
33 243 of cases, at least in the initial stages of disease. Glucocorticoids tend to be the most
34
35 244 appropriate and effective of treatments. Dexamethasone (0.05mg/ kg q 24-48h) or
36
37 245 prednisolone (1.0mg/kg q 24h) are generally helpful, although the degree of resolution may
38
39 246 depend on ongoing allergen exposure.
40
41
42
43
44 247 Several antihistamines, such as diphenhydramine (1.0mg/kg q 12h - 2mg/kg q 12h) or
45
46 248 hydroxyzine (1.0mg/kg q 8-24h) may help in some cases alone, or alongside glucocorticoids.
47
48 249 Similarly, use of the tricyclic antidepressant doxepin (1.0mg/kg q 12-24h - 2mg/kg q 12-24h)
49
50 250 can at least to enable a reduced glucocorticoid dosage.
51
52
53
54
55 251
56
57
58
59 252
60

253 **Summary**

254 Pruritus in the equine patient is a condition that can be both simple, and frustrating to treat.
255 Both thorough history taking, and even more thorough sampling is the main-stay of
256 effective diagnosis and therapy. Treatment of parasitic diseases not only requires owners to
257 be committed to on-going care, but also veterinarians to be responsible regarding their
258 recommendation of topical products. Allergic dermatoses are undoubtedly challenging
259 conditions to treat, but it is important to address the disease as a whole, as opposed to
260 reliance on anti-inflammatory drug therapy.

261 **Word Count: 2755**

262

263

264

265

266

267

268

269

270

271

272

273

274

1
2
3
4
5
6
7
8
9
10
11
12
13
14
15
16
17
18
19
20
21
22
23
24
25
26
27
28
29
30
31
32
33
34
35
36
37
38
39
40
41
42
43
44
45
46
47
48
49
50
51
52
53
54
55
56
57
58
59
60

275

276 Figure 1: This chart demonstrates the most common differentials of equine pruritic disease,
277 and their associated predilection sites. Atopic dermatitis, dermatophytosis, and pemphigus
278 are associated to all sites and are generalised by nature.

279

280 Figure 2: A chorioptic mite under microscopy. Image provided by Fernando Malanana

281

282 Figure 3: A flow chart demonstrating the sequence of steps required for effective
283 investigation of the pruritic horse.

284

285 Figure 4: A horse displaying severe abrasions as a result of paraneoplastic pruritus,
286 secondary to a renal carcinoma. This horse was diagnosed on rectal palpation of the renal
287 mass. Image provided by Fernando Malanana.

288

289 Figure 5: *Damalinia equi* louse identified on microscopy. The large head and mouth parts
290 give this specimen the colloquial name of ‘chewing louse’. Image provided by Fernando
291 Malanana.

292

293 Figure 6: A cob gelding with alopecia, crusting, and hyperaemia of the medial metatarsal
294 region secondary to rubbing as a result of *Chorioptes* infestation. Long feathered breeds are
295 predisposed to this condition.

296

297 Figure 7: Traumatic superficial pyoderma over the left shoulder of a horse. This is a result of
298 atopic dermatitis.

1
2
3 299
4
5

6 300 Figure 8: The same cob gelding displayed in Figure 5. The alopecic areas of mane and tail,
7
8 301 brittle hair, and chronically thickened skin are indicative of lesions as a result of *Culicoides*
9
10 302 hypersensitivity.
11
12

13 303
14

15 304 Figure 9: A sub-dermal IDAT being performed over the left-hand side of the neck in a horse.
16
17

18 305
19

20 306
21

22 307
23

24 308
25

26 309
27

28 310
29

30 311
31

32 312
33

34 313
35

36 314
37

38 315
39

40 316
41

42 317
43

44 318
45

46 319
47
48
49
50
51
52
53
54
55
56
57
58
59
60

1
2
3
4
5
6
7
8
9
10
11
12
13
14
15
16
17
18
19
20
21
22
23
24
25
26
27
28
29
30
31
32
33
34
35
36
37
38
39
40
41
42
43
44
45
46
47
48
49
50
51
52
53
54
55
56
57
58
59
60

References

BERGVALL, K., (2005). Advances in acquisition, identification, and treatment of equine ectoparasites. *Clinical Techniques in Equine Practice*, 4(4), pp.296-301.

GEHLEN, H., BRUNNER, M., KLIER, J. AND REESE, S., (2016). Therapy of summer eczema using Insol (R) Dermatophyton-a field study. *Pferdeheilkunde*, 32(4), pp.306-315.

IKOMA, A., STEINHOFF, M., STÄNDER, S., YOSIPOVITCH, G. AND SCHMELZ, M., (2006). The neurobiology of itch. *Nature reviews neuroscience*, 7(7), p.535.

KNOTTENBELT, D.C., (2012). The approach to the equine dermatology case in practice. *Veterinary Clinics of North America: Equine Practice*, 28(1), pp.131-153

LOEFFLER, A., HERRICK, D., ALLEN, S. AND LITTLEWOOD, J.D., (2018). Long-term management of horses with atopic dermatitis in southeastern England: a retrospective questionnaire study of owners' perceptions. *Veterinary dermatology* 9: 526–e176.

MUELLER, R.S., BERGVALL, K., BENSIGNOR, E. AND BOND, R., (2012). A review of topical therapy for skin infections with bacteria and yeast. *Veterinary dermatology*, 23(4), pp.330-e62.

- 341 REINEMEYER, C.R. AND NIELSEN, M.K., (2014). Review of the biology and control of *Oxyuris*
342 *equi*. *Equine Veterinary Education*, 26(11), pp.584-591.
- 343
- 344 SCHAFFARTZIK, A., HAMZA, E., JANDA, J., CRAMERI, R., MARTI, E. AND RHYNER, C., (2012).
345 Equine insect bite hypersensitivity: what do we know?. *Veterinary immunology and*
346 *immunopathology*, 147(3), pp.113-126.
- 347
- 348 VANDENABEELE, S.I., WHITE, S.D., AFFOLTER, V.K., KASS, P.H. AND IHRKE, P.J., (2004).
349 *Pemphigus foliaceus* in the horse: a retrospective study of 20 cases. *Veterinary*
350 *dermatology*, 15(6), pp.381-388.
- 351
- 352 WHITE, S.D., (2005). Advances in equine atopic dermatitis, serologic and intradermal allergy
353 testing. *Clinical Techniques in Equine Practice*, 4(4), pp.311-313.
- 354
- 355 WHITE, S.D., (2015). A diagnostic approach to the pruritic horse. *Equine Veterinary*
356 *Education*, 27(3), pp.156-166.
- 357
- 358 WHITE, S.D. VANDENABEELE, S.I.J., DRAZENOVICH, N.L. AND FOLEY, J.E., (2006). *Malassezia*
359 species isolated from the intermammary and preputial fossa areas of horses. *Journal of*
360 *veterinary internal medicine*, 20(2), pp.395-398.

1
2
3 365
4
5
6 366
7
8 367
9
10 368
11
12
13
14
15
16
17
18
19
20
21
22
23
24
25
26
27
28
29
30
31
32
33
34
35
36
37
38
39
40
41
42
43
44
45
46
47
48
49
50
51
52
53
54
55
56
57
58
59
60

Confidential: For Review Only

1 Diagnosis and management of the itchy horse

2 Ben Curnow

3 benc@liv.ac.uk

4 07595940073

5 Leahurst Equine Practice, University of Liverpool, Chester High Road, Neston, Wirral CH64

6 2TN, United Kingdom

7 Word Count: 2958

1
2
3
4
5
6
7
8
9
10
11
12
13
14
15
16
17
18
19
20
21
22
23
24
25
26
27
28
29
30
31
32
33
34
35
36
37
38
39
40
41
42
43
44
45
46
47
48
49
50
51
52
53
54
55
56
57
58
59
60

Diagnosis and management of the itchy horse

Abstract

Out in the field, it can be particularly challenging to work up a case of the itchy horse. The history can be vague, the patient is large with a dense coat, and the microscope is located back at the practice. Management can also cause frustration for both the clinician and the client, with tasks that may be manageable for a dog and cat proving impractical in ponies and horses. The aim of this article is to outline some of the common causes of pruritus in horses, how to get an accurate diagnosis, and how to effectively treat them.

Introduction

Although the definition of pruritus has been stated as the ‘unpleasant sensation that triggers a desire to scratch’ (Ikoma et al, 2006), scratching is not necessarily a clinical sign readily displayed by horses that are pruritic. They are far more likely to bite, rub, or chew at sites that are itchy, and these signs are considered indicative of pruritus in equine medicine. The presentation of pruritus in horses is highly distressing to owners. Not only can the horse inflict a significant degree of self-trauma, but paddock fencing, field shelters, and even expensive rugs will not go unharmed in a horse’s attempt to resolve a persistent itch. Home therapies are numerous, and it is rare that clinicians are not presented with a patient that has not already been bathed in shampoo or cream that may or may not have ingredients stated on the bottle. Therefore, a good history is paramount, followed by a suitable clinical examination and sampling. Most dermatological samples obtained from a primary visit can

be interpreted in-house for a very limited cost. All that is required is a decent microscope, slides, and paraffin oil.

History

A thorough history should be acquired when dealing with a pruritic case. Signalment of a case is obviously important (age, breed, sex, etc), but much of what needs to be acquired can be ascertained from six questions (White, 2015):

- Check that the horse is pruritic. Pruritus often presents with chewing/biting, stamping, or rubbing. This can be focal or generalised in distribution, with many secondary skin changes appearing from self-inflicted trauma.
- How did the problem present and how has it changed?
- How has the owner treated the horse, and what effect has this had? This is especially important, as owners will have inevitably applied something to the skin, whether ingredients are stated on the bottle, or not.
- What is the horse's normal routine and environment? It is also important to gauge whether or not the horse has contact with other horses, and if any other in-contacts (horses/humans) are affected regarding contagion.
- What is the horse's diet (including turnout pasture)?
- Is there a seasonality to the horse's pruritus, or any potential triggers?

Physical Examination

A general examination of the horse is vital. This could reveal indicators of another cause for dermatological disease and pruritus, such as pars pituitary intermedia dysfunction (PPID), pemphigus foliaceus, or liver disease (Knottenbelt, 2012). It is important to move the horse

1
2
3
4
5
6
7
8
9
10 54 into a well-lit area for dermatological examination, not only to identify any possible
11
12 55 ectoparasites, but to characterise the lesions and clinical pattern of the case presentation.
13
14 56
15
16 57 It is imperative to discern whether the pruritus is generalised or focused to a particular
17
18 58 bodily region. This can significantly affect the likelihood of certain differential diagnoses
19
20 59 (Figure 1).
21
22 60

23 61 **What samples to take?**
24
25 62

26
27 63 **Infectious dermatoses:** Suspicion of parasitic cause for pruritus in equine species is of high
28
29 64 priority, and sampling is relatively straight forward. Equipment required for sampling is
30
31 65 listed in Box 1. Samples that should be taken upon an initial consultation are as follows:

- 32 66
- 33 67 • **Coat brushings:** Brush the coat using a stiff brush. The author prefers the use of a
34 68 denture tooth brush, and a clear petri-dish for collection of extracted material.
35
36 69 Follow this exercise by clipping the area brushed and repeating the brushing
37
38 70 process. This can help to readily capture mites and lice hiding deeper beneath
39
40 71 heavily coated/feathered areas (Bergvall, 2005).
41
42 72 • **Hair plucks:** These can be used for identification of louse eggs (Bergvall, 2005).
43
44 73 Should dermatophytosis be suspected, peripheral lesion hair plucks can be
45
46 74 submitted for rapid dermatophyte qPCR, or fungal culture as a gold standard. These
47
48 75 should be stored in a sterile bottle or paper envelope for transport.
49
50 76 • **Tape strips:** Acetate tape strips can be applied to pruritic areas for use in identifying
51
52
53
54
55
56
57
58
59
60

perianal area with scotch tape to identify *Oxyuris equi* eggs (Reinemeyer & Nielsen, 2014).

- **Cytology:** Exudative lesions can readily be sampled by impression smear onto a microscope slide or acetate tape, and cytology of the impression viewed by Wright-Giemsa (Diff-Quik) stain. This technique is particularly useful in gaining a rapid diagnosis of pyoderma.

Box 1: A consolidated list of items that are useful for dermatological investigations.

- Sellotape
- Scissors
- Microscopy Slides
- Paraffin Oil + Pipette
- Scalpel Blades
- Artery Forceps
- Denture Toothbrush
- Petri-dish
- Local Anaesthetic
- Biopsy Punch (6-8mm)
- Microbiological Swabs
- Sampling Pots



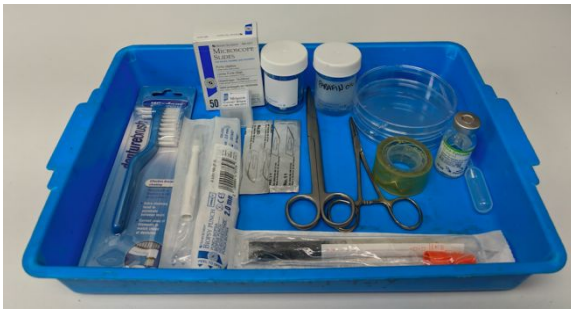

1
2
3
4
5
6
7
8
9
10
11
12
13
14
15
16
17
18
19
20
21
22
23
24
25
26
27
28
29
30
31
32
33
34
35
36
37
38
39
40
41
42
43
44
45
46
47
48
49
50
51
52
53
54
55
56
57
58
59
60

Infectious	Immunological	Miscellaneous
Lice: <i>Haematopinus asini</i> , <i>Damalinia equi</i>	Atopic Dermatitis	Drug reaction
Mites: <i>Chorioptes spp</i> , <i>Sarcoptes scabiei</i> , <i>Trombicula</i> <i>autumnalis</i> , <i>Dermanyssus</i> <i>gallinae</i>	<i>Culicoides</i> hypersensitivity	Hepatic dysfunction
Biting flies and insects	Contact hypersensitivity	Multisystemic eosinophilic epitheliotropic syndrome
Fungal: Dermatophilosis, <i>Malassezia dermatitis</i>	Food allergy	Paraneoplastic pruritus
Bacteria: Dermatophytosis,		

Should these samples not produce a significant diagnosis, the second consultation should involve the collection of **skin scrapings** and possible **punch biopsy**, depending on the clinical picture. Superficial scrapes can be used to identify parasites such as *Chorioptes spp* (Figure 2) and *Trombicula autumnalis*. Deeper scrapings can be used for identification of burrowing mites, such as *Demodex spp*, which could be suspected in PPID or systemically compromised patients (Bergvall, 2005) (Knottenbelt, 2012). Demodicosis is exceptionally rare in equine patients, but are exceptionally rare in the equine patient. If no parasites can be identified, it is still justified to treat for parasitic causes prior to investigation of other pruritic diseases (Figure 3). Tissue culture can be performed from punch biopsy should dermatophilosis be suspected. Multiple punch biopsies (at least 12) should be taken following cytological indication if an attempt to diagnose pemphigus foliaceus is to be made (Vandenabeele et al, 2004). This will normally present with crusting and possible pruritus. Other rare causes of pruritus, such as hepatocutaneous syndrome or paraneoplastic pruritus (Figure 4), require further blood work to aid in diagnosis, and even possible rectal palpation and abdominal ultrasonography.

The most common parasitic and infectious aetiologies are outlined below (Table 1), along with their appropriate treatments (Table 2).

pyoderma, <i>Staphylococcal</i> folliculitis		
Endoparasite: <i>Oxyuris equi</i>		

Table 1: Differential diagnosis for equine pruritus.

Infectious Dermatoses

Pediculosis: Both *Damalinia equi* (Figure 5) and *Haematopinus asini* are host specific obligate parasites, but are able to survive for a number of weeks in rugs and bedding. They are always spread by contact, and asymptomatic carriers exist. Due to the inability of lice to reproduce above 39°C, the incidence of pediculosis is much higher during the autumn and winter months. Young and geriatric animals are most often affected, likely due to the winter haircoat that is often not clipped in these animals. Topical treatment is recommended, but coat clipping is advisable to ensure penetration of insecticidal agents to the skin.

Chorioptic mange: *Chorioptes bovis* (feather mites) complete their life cycle on the host during a 3 week period but can survive in the environment for approximately 70 days, allowing for a significant degree of re-infestation if the environment is not treated. The limbs of the horse are predominantly affected, and sampling for mites is most easily achieved when the hair of the limb is short/clipped; long feathers inhibit capture of the mites by superficial brushing. Crusting and alopecia as a result of self-trauma is very common (Figure 6). Despite the classic presentation, sampling can sometimes prove unrewarding, which has led to suspicion on the authors part that some horses carry a

1
2
3
4
5
6
7
8
9
10
11
12
13
14
15
16
17
18
19
20
21
22
23
24
25
26
27
28
29
30
31
32
33
34
35
36
37
38
39
40
41
42
43
44
45
46
47
48
49
50
51
52
53
54
55
56
57
58
59
60

127 degree of hypersensitivity to these mites, accounting for the excessive pruritic reaction, yet
128 apparent low burden of mites.
129
130 *Trombiculidiasis*: Trombiculid adults and nymphs are free living, and normally found in areas
131 based on chalky soil. Infestations tend to occur during the late summer and early autumn,
132 with larvae and nymphs identified in the serous ooze from pruritic lesions. However, due to
133 their short feeding period on the host, locating larvae and adults can prove difficult.
134
135 *Oxyuris equi*: Female pinworms reside in the dorsal colon as adults, but deposit large numbers
136 of eggs within the perianal region in what appears to be a suicidal event (Reinemeyer &
137 Nielsen, 2014). The eggs are deposited using a highly proteinaceous fluid. This has been
138 hypothesised to cause direct irritation to the skin, or possible immunogenic reaction. What is
139 apparent is that some individuals do not display tail rubbing behaviour despite harbouring a
140 pinworm burden. The identification of eggs on tape impression, or dead adults and
141 proteinaceous material at the perianal region is indicative of infection, but it is not
142 uncommon for owners to scupper this stage of investigation by washing the area prior to
143 examination. Treatment is directed towards appropriate anthelmintic control, targeting egg
144 laying adults. However, no anthelmintic product is currently recognised as specific for
145 treatment of *Oxyuris equi*. As such, choosing an effective wormer can prove difficult,
146 especially considering the continued threat of anthelmintic resistance. ~~Oral administration is~~
147 ~~usually sufficient, but some clinicians advocate rectal administration of macrocyclic lactones~~
148 ~~or pyrantel embonate in an attempt to closer target egg-laying adults. There appear to be~~
149 ~~fewest reports of benzimidazole resistance in cases of pinworm. It may therefore be~~
150 ~~appropriate to treat affected horses with repeated doses of anthelmintics such that younger~~

L4 larvae are killed as they mature. At present, the author uses 3 doses of fenbendazole or pyrantel embonate, at 2–3 week intervals in persistent severely affected cases. The use of rectally administered or perianal topical anthelmintics is sometimes suggested, but it is unclear if these are beneficial.

The topic of anthelmintic resistance is unavoidable with regards to pruritus in the horse. Although the majority of therapies for ectoparasites in the horse are topical, there has been a recent trend towards systemic application of doramectin macrocyclic lactones offers for a fast, temporary resolution of albeit short-lived, *Chorioptes* mites (Rendle et al., 2007) treatment option. Not only is this product unlicensed for use in equine species, but its effect on intestinal helminths at the recommended subcutaneous dose is not well documented completely unknown in horses, despite common use of avermectins in the control of parasitism in livestock animals (Baltzell et al., 2015). Implications, such as anthelmintic resistance, should be considered when selecting doramectin for use in horses. It also allows for owners minimise their efforts towards prevention of the problem recurring.

1
2
3
4
5
6
7
8
9
10 173
11 174
12 175

Condition	Drug	Product	Protocol
Pediculosis & Trombiculidiasis	5% w/v Cypermethrin (cis:trans 50:50)	Deosect (Zoetis)	Apply to horse as a spray thoroughly twice, two weeks apart.
	0.08% v/v Piperonyl butoxide 0.04 w/v pyrethrum extract	Dermoline Shampoo for Horses (Day Son and Hewitt)	Bath the horse thoroughly twice, two weeks apart. Leave applied for 20 minutes before rinsing.
Chorioptic mange	1% Selenium Sulphide	Head and Shoulders Clinically Proven Solutions (P&G)	Bath affected arease thoroughly once a week for 4 weeks. Leave applied for 20 minutes before rinsing.
	0.25% w/v Fipronil	Frontline Spray (Boehinger Ingleheim)	Apply generously to clipped limbs, until skin soaked. Wash limbs in shampoo prior to application.
	10mg/ml Doramectin	Dectomax (Elanco)	2 subcutaneous injections at 0.3mg/Kg, two weeks apart
	5% Lime Sulphur Solution	LimePlus Dip (Dechra)	Wash limbs in shampoo prior to application of dip. 50ml diluted in 1 litre of water, applied to the affected region. Do not rinse.
Culicoides hypersensitivity	25% Benzyl benzoate	Killitch (Car & Day & Martin)	Pour on over mane and tail head and work in.
	4% w/v Permethrin (cis:trans 80:20)	Switch (Day Son & Hewitt)	Pour on over mane and tail head and work in.

Table 2: Common medical therapies used for ectoparasite control.

176
177
178
179
180
181
182
183
184
185
186
187
188
189
190
191
192
193
194
195
196
197
198
199
200

Parasitic causes of pruritus are often contagious, and decontamination of stabling facilities is of utmost importance. Clearing bedding and washing down floors and walls with a commercial bleach product is usually sufficient. The frustrating treatment point is in-contact animals, and their associated stabling, which is often adjacent to that of the treated animal. Many animals may be asymptomatic carriers, especially with regards to chorioptic mites, and pinworm. As such, it is advisable to check in-contact animals and to advise control in an appropriate and sympathetic manner.

Pyoderma-and-Dermatophytosis: Skin infections involving bacteria ~~or fungi~~ are very variable in their pruritic level, and can present as more painful than itchy. However, bacterial infections can often be secondary to trauma following pruritus (Figure 7), and *Malassezia* overgrowth in the intermammary region of mares has been reported to be intensely pruritic. These cases result in tail rubbing and irritation of the abdomen (White et al, 2006). Identification of infectious microorganisms relies on cytology for basic diagnosis, which can then lead to topical therapy. Impression smears or tape impressions are a useful first line test, which can later be followed by tissue biopsy if the investigation requires it. Deep fungal infections require a biopsy culture for confirmation of diagnosis.

Although systemic antimicrobials can be efficacious in pyoderma cases, they can be associated with adverse events, and increased costs of treatment. An added concern is that of antimicrobial resistance following their systemic use. As such, the use of topical agents for the treatment of superficial bacterial infections is preferable. A plethora of products are available, although with limited evidence for their efficacy. However, review of the use of

1
2
3
4
5
6
7
8
9
10
11
12
13
14
15
16
17
18
19
20
21
22
23
24
25
26
27
28
29
30
31
32
33
34
35
36
37
38
39
40
41
42
43
44
45
46
47
48
49
50
51
52
53
54
55
56
57
58
59
60

201 chlorhexidine, benzoyl peroxide, sodium hypochlorite, and silver sulfadiazine in small animal
202 practice can be easily translated into equine practice (Mueller et al., 2012) (Table 3).

203
204
205
206
207 Table 3: Commonly used topical antimicrobial agents.

Drug	Product	Product
Chlorhexidine gluconate, Miconazole nitrate	Malaseb (Dechra)	Wet the area thoroughly. Massage into affected region, and leave to stand for 10 minutes before rinsing. Apply twice a week for 4 weeks.
Benzoyl peroxide	Paxutol (Virbac)	Bathe area for 5 minutes, followed by 10 minutes of contact time prior to washing through. Apply twice a week for 4 weeks.
Sodium hypochlorite	Vetericyn Spray (Innovacyn)	Spray onto affected region once a day until lesion resolves.
Silver sulfadiazine	Flamzine cream (Smith and Nephew)	Apply cream to affected region twice a day. Activity can be enhanced through application following treatment with chlorhexidine or benzoyl peroxide.

208
209 Fungal Infection: Rarely is in the horse, dermatophytosis is rarely pruritic, in the horse.
210 Superficial dermatophytosis more commonly presents with crusting, in association with
211 alopecia that can be generalised, or more focal in nature ('ringworm'). Diagnosis is achieved

Commented [CH1]: maybe rephrase

via PCR or culture of plucked hairs from the periphery of the lesions. Deep fungal infections require a biopsy culture for confirmation of diagnosis.

Malassezia overgrowth in the intermammary region of mares has been reported to be intensely pruritic. These cases result in tail rubbing and irritation of the abdomen (White et al, 2006)

The treatment of fungal infections in horses can vary. Superficial dermatophytosis is usually self-limiting, but topical treatment is often pursued to help hasten recovery from this highly contagious condition. Topical 2% enilconazole (Imaverol; Elanco) is the most popular solution, and is applied to the affected areas four times with 3-4 day intervals. ~~but~~ Chlorhexidine gluconate and miconazole nitrate (Malaseb; Dechra) at 2-4% can ~~also~~ be considered effective, and is effective in the treatment of intermammary *Malassezia*.

Treatment of deep mycosis is more frustrating, and the use of systemic antifungals is both lacking in evidence and expensive. Griseofulvin (5–10 mg/kg or 100 mg/kg by mouth every 24 hours) is occasionally used, but precautions should be taken regarding its use in pregnant animals, and handling by pregnant women, due to potential teratogenic effects.

Allergic Dermatoses

Despite the high prevalence of *Culicoides* hypersensitivity within the equine population (which is often diagnosed on clinical signs alone) (Figure 8), other cutaneous manifestations of hypersensitivities are relatively rare. Pruritus and urticaria are the common clinical presentations of both equine food allergy and equine atopy. To distinguish between the two, horses can be fed a novel exclusion diet to aid in the diagnosis of feed allergy. This can

1
2
3
4
5
6
7
8
9
10 234 be made up of 5-10Kg of Lucerne nuts per day for 4-6 weeks. Many horses in the United
11
12 235 Kingdom have not been exposed to Timothy hay, which is a suitable alternative to Lucerne
13
14 236 nuts. Should the pruritus resolve, re-challenge introduction of previous feeds can be
15
16 237 performed to identify the offending substance. Diagnosis by serology and intradermal tests
17
18 238 are not well established for *Culicoides* hypersensitivity (Schaffartzik et al, 2012) and most
19
20 239 serological reactions are considered to have poor reproducibility, failing to correlate with
21
22 240 Intradermal Allergen Test (IDAT) (Figure 9). False-positive reactions are also considered
23
24 241 common.

25
26 242 If pruritus persists despite performance of a food exclusion trial, then a diagnosis of equine
27
28 243 atopy can be made. This can be seasonal or non-seasonal in appearance, depending on the
29
30 244 allergens involved. Management of these cases can be divided into four broad categories:
31
32 245

33 246 *Allergen avoidance*: The most effective means of controlling an allergen, is to eliminate the
34
35 247 causal factor. This is more easily said than done, and identifying allergens associated with
36
37 248 atopy in horses is notoriously variable. The gold standard form of testing is the IDAT, and is
38
39 249 most commonly performed by referral dermatologists. Storage mites, moulds, danders, and
40
41 250 pollens are considered the most important allergens to procure a reaction. However, a
42
43 251 ~~reaction to wool indicates to an owner that removal of their pet sheep from the premises~~
44
45 252 ~~would be advisable.~~ Appropriate use of light weight wrap-rugs (Boett) can provide a suitable
46
47 253 barrier to biting flies and *Culicoides* midges, especially when peak flight times during the
48
49 254 twilight hours cannot be avoided. Any clothing utilised should be washed once a week at
50
51 255 60°C to remove potential build-up of dust mite allergens. This is often onerous and time
52
53 256 consuming for owners. Washing the horse once a week in shampoo is a suitable

compromise, as it has other therapeutic benefits, as well as removing the allergens from the horse's skin.

Barrier function: Attempts to minimise trans-epidermal water loss in canine species is achieved through the use of topical shampoos containing linoleic acid, such as Allermyl (Virbac) or Coatex (VetPlus). Cooler seasons can inhibit owners from performing this. Dietary supplementation with essential fatty acids can also be attempted, and some success has been noted with supplements such as Flaxseed/Linseed oil. This supplement has one of the highest natural sources of alpha-linoleic acid, and can easily be introduced to the diet gradually.

Allergen-specific immunotherapy (ASIT): Identification of causal antigens by IDAT is beneficial for the formulation of ASIT. Although very few blinded control trials exist to justify its use in horses, recent retrospective studies suggest some benefit to its use as an adjunctive therapy in allergic horses (Leoffler et al., 2018). ASIT is usually given by intradermal injection. No matter the protocol used, and the increment increase in dose, a minimum of 12 months should be allowed to evaluate whether the treatment has been effective so as to avoid seasonal variation in allergen load. ASIT is also known to take up to 9 months to have a significant effect. Unfortunately, its use for *Culicoides* hypersensitivity has shown minimal benefit, nominally due to the lack of specificity regarding which *Culicoides* proteins are responsible for the hypersensitivity reaction, and the concentration of the proteins achieved in ASIT.

There is one published report regarding the use of a *Trichophyton spp.* vaccine (Insol Dermatophyton; Boehringer Ingelheim) to aid in minimising clinical signs of *Culicoides*

1
2
3
4
5
6
7
8
9
10 281 hypersensitivity (Gehlen et al., 2016). ~~Although~~ the results were not significant, but there
11
12 282 ~~was there is~~ discussion of ~~acertainly~~ potential basis for the vaccine constituents encouraging
13
14 283 an immunomodulatory shift. Considering the added requirements for importing the product
15
16 284 to the UK, the potential for injection site reactions, and the off-licence use of the vaccine,
17
18 285 there is little to justify the use of this product in the therapy of *Culicoides* hypersensitivity.
19
20 286 *Anti-inflammatory drug therapy:* Pharmacotherapy of skin allergies is applied in the majority
21
22 287 of cases, at least in the initial stages of disease. Glucocorticoids tend to be the most
23
24 288 appropriate and effective of treatments. Dexamethasone (0.05mg/ kg q 24-48h) or
25
26 289 prednisolone (1.0mg/kg q 24h) are generally helpful, although the degree of resolution may
27
28 290 depend on ongoing allergen exposure.
29
30 291 Several antihistamines, such as diphenhydramine (1.0mg/kg q 12h - 2mg/kg q 12h) or
31
32 292 hydroxyzine (1.0mg/kg q 8-24h) may help in some cases alone, or alongside glucocorticoids.
33
34 293 Similarly, use of the tricyclic antidepressant doxepin (1.0mg/kg q 12-24h - 2mg/kg q 12-24h)
35
36 294 can at least to enable a reduced glucocorticoid dosage.
37
38
39 295 **Summary**
40
41 296 Pruritus in the equine patient is a condition that can be both simple, and frustrating to treat.
42
43 297 Both thorough history taking, and even more thorough sampling is the main-stay of
44
45 298 effective diagnosis and therapy. Treatment of parasitic diseases not only requires owners to
46
47 299 be committed to on-going care, but also veterinarians to be responsible regarding their
48
49 300 recommendation of topical products. Allergic dermatoses are undoubtedly challenging
50
51 301 conditions to treat, but it is important to address the disease as a whole, as opposed to
52
53 302 reliance on anti-inflammatory drug therapy. Both licenced and unlicensed therapeutics exist
54
55
56
57
58
59
60

when treating the pruritic horse. As such, it is important to follow the cascade when formulating a treatment protocol.

Word Count: 2958755

Figure 1: This chart demonstrates the most common differentials of equine pruritic disease, and their associated predilection sites. Atopic dermatitis, dermatophytosis, and pemphigus are associated to all sites and are generalised by nature.

Figure 2: A chorioptic mite under microscopy. Image provided by Fernando Malanana

Figure 3: A flow chart demonstrating the sequence of steps required for effective investigation of the pruritic horse.

Figure 4: A horse displaying severe abrasions as a result of paraneoplastic pruritus, secondary to a renal carcinoma. This horse was diagnosed on rectal palpation of the renal mass. Image provided by Fernando Malanana.

Figure 5: *Damalinia equi* louse identified on microscopy. The large head and mouth parts give this specimen the colloquial name of 'chewing louse'. Image provided by Fernando Malanana.

1
2
3
4
5
6
7
8
9
10 325
11
12 326 Figure 6: A cob gelding with alopecia, crusting, and hyperaemia of the medial metatarsal
13
14 327 region secondary to rubbing as a result of *Chorioptes* infestation. Long feathered breeds are
15
16 328 predisposed to this condition.
17
18 329
19 330 Figure 7: Traumatic superficial pyoderma over the left shoulder of a horse. This is a result of
20
21 331 atopic dermatitis.
22
23 332
24
25 333 Figure 8: The same cob gelding displayed in Figure 5. The alopecic areas of mane and tail,
26
27 334 brittle hair, and chronically thickened skin are indicative of lesions as a result of *Culicoides*
28
29 335 hypersensitivity.
30
31 336
32 337 Figure 9: A sub-dermal IDAT being performed over the left-hand side of the neck in a horse.
33
34 338
35
36 339
37
38 340
39
40 341
41
42 342
43
44 343
45
46 344
47
48 345
49
50 346
51 347
52
53
54
55
56
57
58
59
60

References

- BALTZELL, P., ENGELKEN, T. and O'CONNOR, A.M., (2015). A critical review and meta-analysis of the magnitude of the effect of anthelmintic use on stocker calf production parameters in Northern US States. *Veterinary parasitology*, 214(1-2), pp.2-11.
- BERGVALL, K., (2005). Advances in acquisition, identification, and treatment of equine ectoparasites. *Clinical Techniques in Equine Practice*, 4(4), pp.296-301.
- GEHLEN, H., BRUNNER, M., KLIER, J. AND REESE, S., (2016). Therapy of summer eczema using Insol (R) Dermatophyton-a field study. *Pferdeheilkunde*, 32(4), pp.306-315.
- IKOMA, A., STEINHOFF, M., STÄNDER, S., YOSIPOVITCH, G. AND SCHMELZ, M., (2006). The neurobiology of itch. *Nature reviews neuroscience*, 7(7), p.535.
- KNOTTENBELT, D.C., (2012). The approach to the equine dermatology case in practice. *Veterinary Clinics of North America: Equine Practice*, 28(1), pp.131-153

1
2
3
4
5
6
7
8
9
10 369 LOEFFLER, A., HERRICK, D., ALLEN, S. AND LITTLEWOOD, J.D., (2018). Long-term
11
12 370 management of horses with atopic dermatitis in southeastern England: a retrospective
13
14 371 questionnaire study of owners' perceptions. *Veterinary dermatology* 9: 526–e176.
15
16 372 MUELLER, R.S., BERGVALL, K., BENSIGNOR, E. AND BOND, R., (2012). A review of topical
17
18 373 therapy for skin infections with bacteria and yeast. *Veterinary dermatology*, 23(4), pp.330-
19
20 374 e62.
21
22 375
23
24 376 REINEMEYER, C.R. AND NIELSEN, M.K., (2014). Review of the biology and control of Oxyuris
25
26 377 equi. *Equine Veterinary Education*, 26(11), pp.584-591.
27
28 378
29 379 RENDLE, D.I., COTTLE, H.J., LOVE, S. and HUGHES, K.J., (2007). Comparative study of
30
31 380 doramectin and fipronil in the treatment of equine chorioptic mange. *Veterinary*
32
33 381 *Record*, 161(10), pp.335-338.
34
35 382
36
37 383 SCHAFFARTZIK, A., HAMZA, E., JANDA, J., CRAMERI, R., MARTI, E. AND RHYNER, C., (2012).
38
39 384 Equine insect bite hypersensitivity: what do we know?. *Veterinary immunology and*
40
41 385 *immunopathology*, 147(3), pp.113-126.
42 386
43 387 VANDENABEELE, S.I., WHITE, S.D., AFFOLTER, V.K., KASS, P.H. AND IHRKE, P.J., (2004).
44
45 388 Pemphigus foliaceus in the horse: a retrospective study of 20 cases. *Veterinary*
46
47 389 *dermatology*, 15(6), pp.381-388.
48
49 390
50 391 WHITE, S.D., (2005). Advances in equine atopic dermatitis, serologic and intradermal allergy
51
52 392 testing. *Clinical Techniques in Equine Practice*, 4(4), pp.311-313.
53
54
55
56
57
58
59
60

- 393
- 394 WHITE, S.D., (2015). A diagnostic approach to the pruritic horse. *Equine Veterinary*
- 395 *Education*, 27(3), pp.156-166.
- 396
- 397 WHITE, S.D. VANDENABEELE, S.I.J., DRAZENOVICH, N.L. AND FOLEY, J.E., (2006). Malassezia
- 398 species isolated from the intermammary and preputial fossa areas of horses. *Journal of*
- 399 *veterinary internal medicine*, 20(2), pp.395-398.

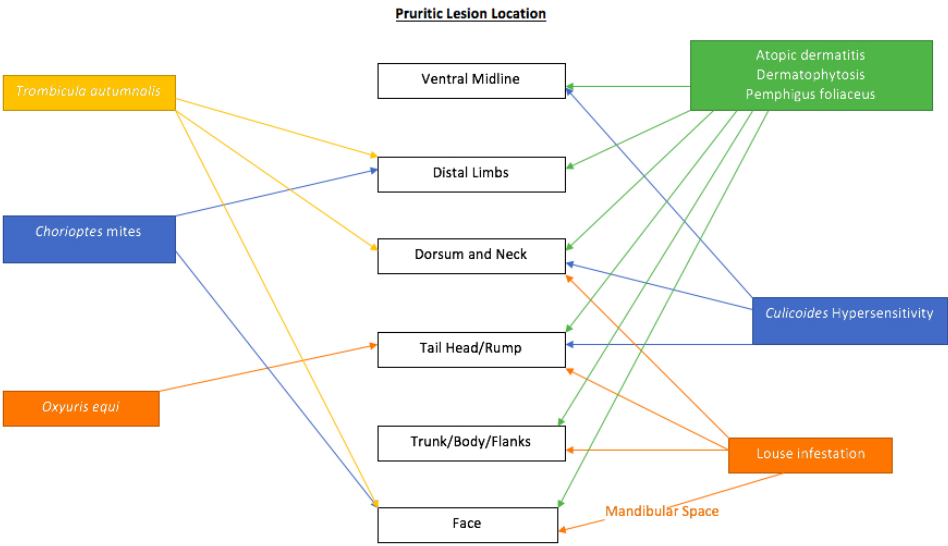

Figure1: This chart demonstrates the most common differentials of equine pruritic disease, and their associated predilection sites. Atopic dermatitis, dermatophytosis, and pemphigus are associated to all sites and are generalised by nature.

323x198mm (72 x 72 DPI)



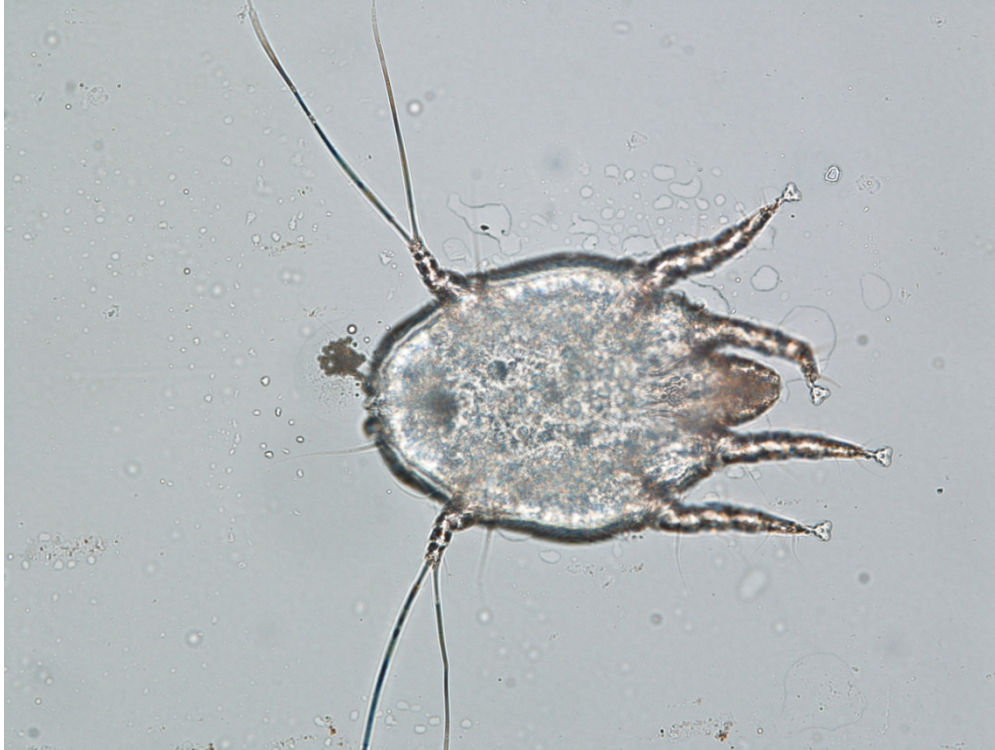

Figure 2: A chorioptic mite under microscopy. Image provided by Fernando Malanana

451x338mm (72 x 72 DPI)

1
2
3
4
5
6
7
8
9
10
11
12
13
14
15
16
17
18
19
20
21
22
23
24
25
26
27
28
29
30
31
32
33
34
35
36
37
38
39
40
41
42
43
44
45
46
47
48
49
50
51
52
53
54
55
56
57
58
59
60

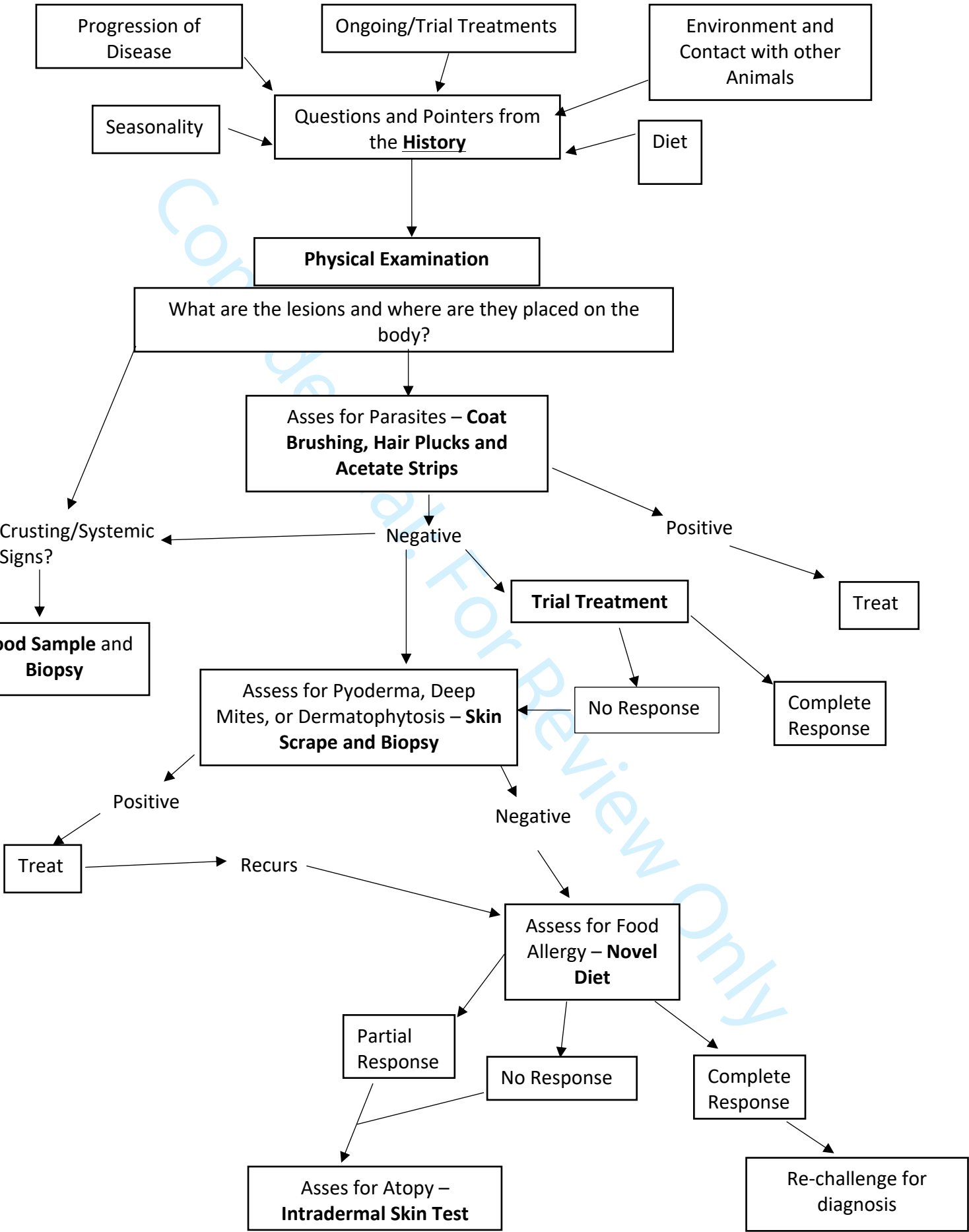

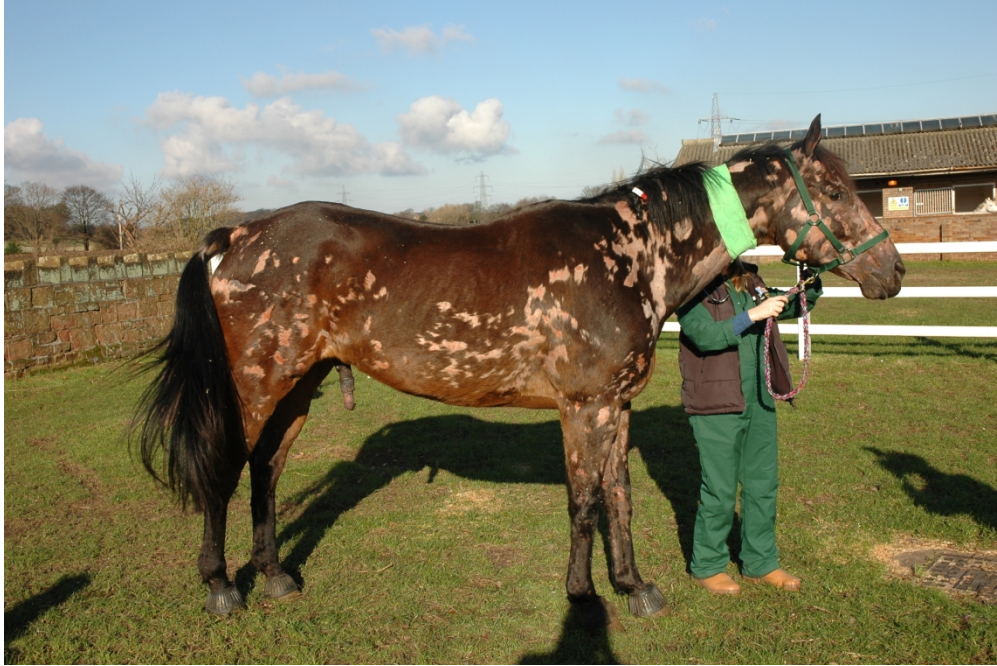

Figure 4: A horse displaying severe abrasions as a result of paraneoplastic pruritus, secondary to a renal carcinoma. This horse was diagnosed on rectal palpation of the renal mass. Image provided by Fernando Malanana.

254x169mm (300 x 300 DPI)

Figure 5: *Damalinia equi* louse identified on microscopy. The large head and mouth parts give this specimen the colloquial name of 'chewing louse'. Image provided by Fernando Malanana.

451x338mm (72 x 72 DPI)



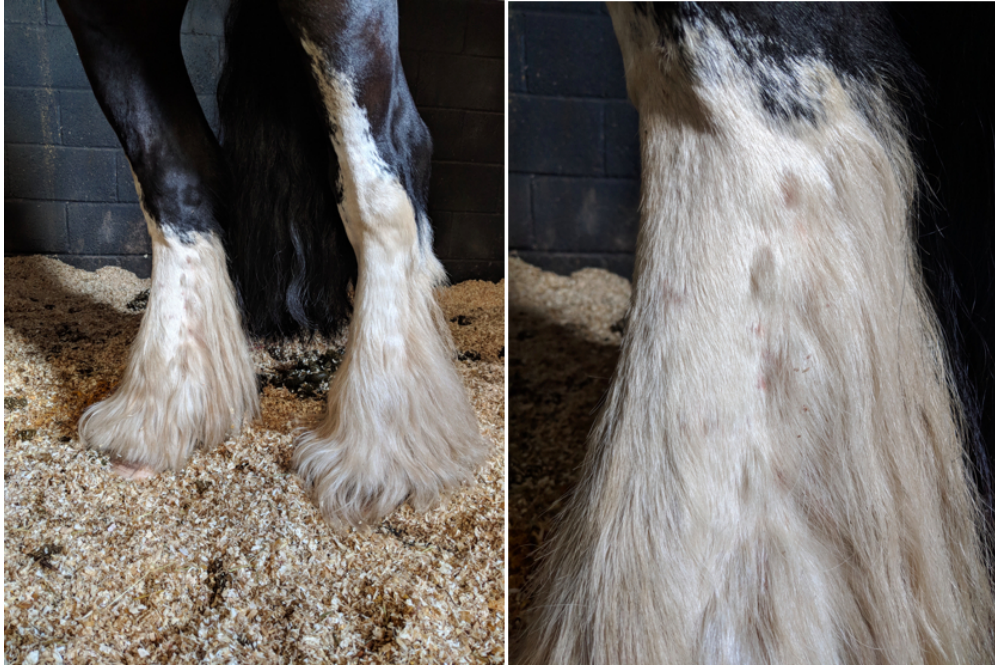

Figure 6: A cob gelding with alopecia, crusting, and hyperaemia of the medial metatarsal region secondary to rubbing as a result of *Chorioptes* infestation. Long feathered breeds are predisposed to this condition.

295x196mm (72 x 72 DPI)



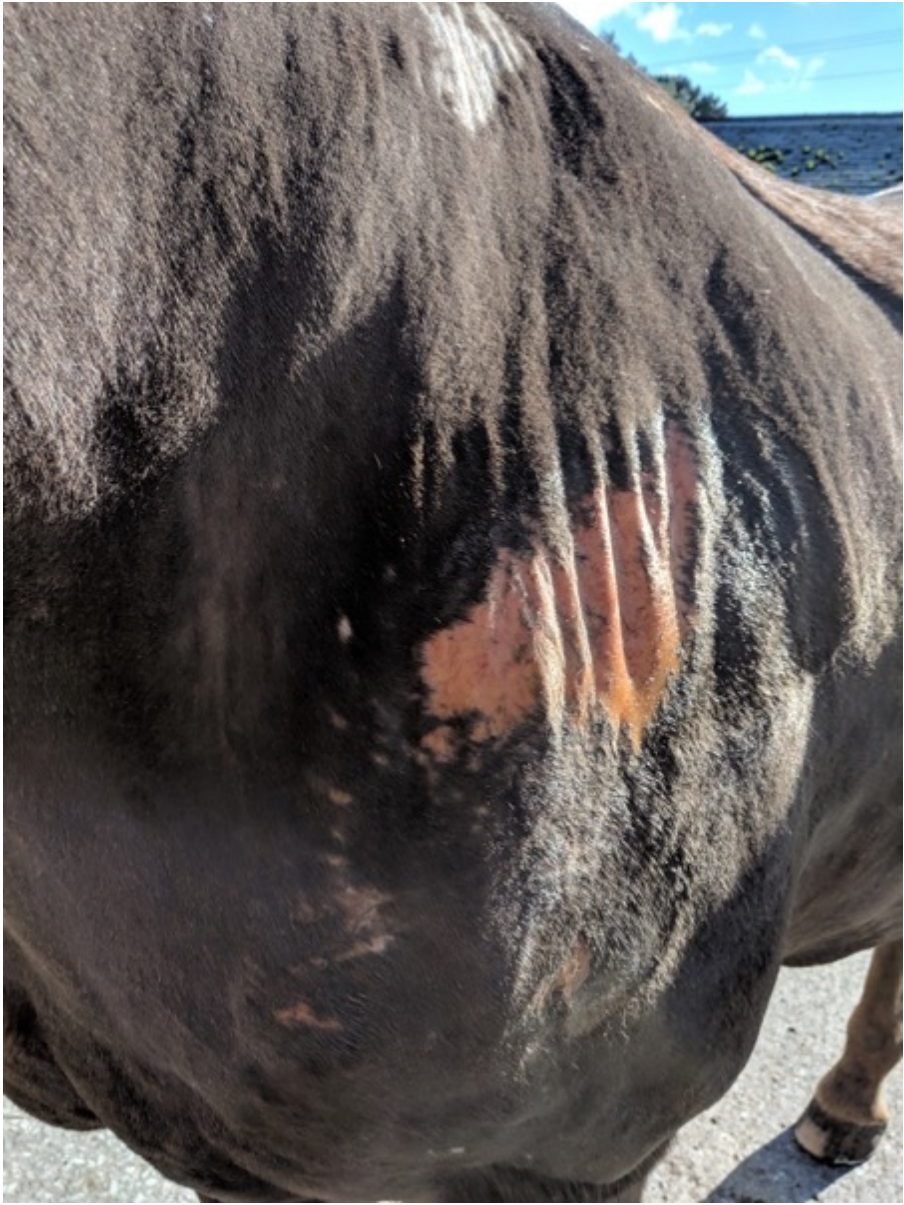

Figure 7: Traumatic superficial pyoderma over the left shoulder of a horse. This is a result of atopic dermatitis.

159x212mm (72 x 72 DPI)



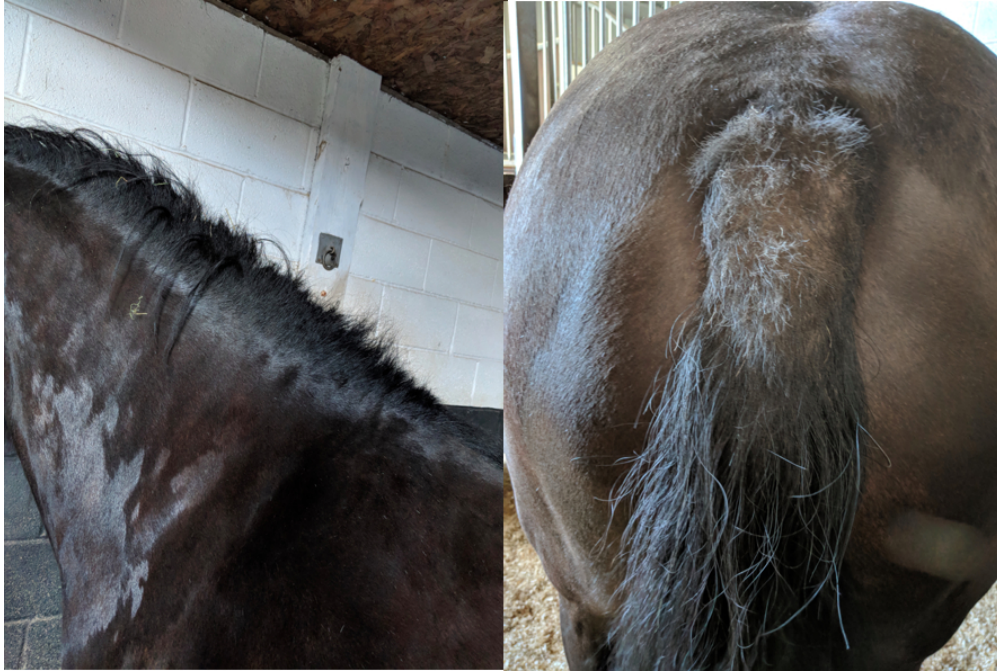

Figure 8: The same cob gelding displayed in Figure 2. The alopecic areas of mane and tail, brittle hair, and chronically thickened skin are indicative of lesions as a result of *Culicoides* hypersensitivity.

312x210mm (72 x 72 DPI)

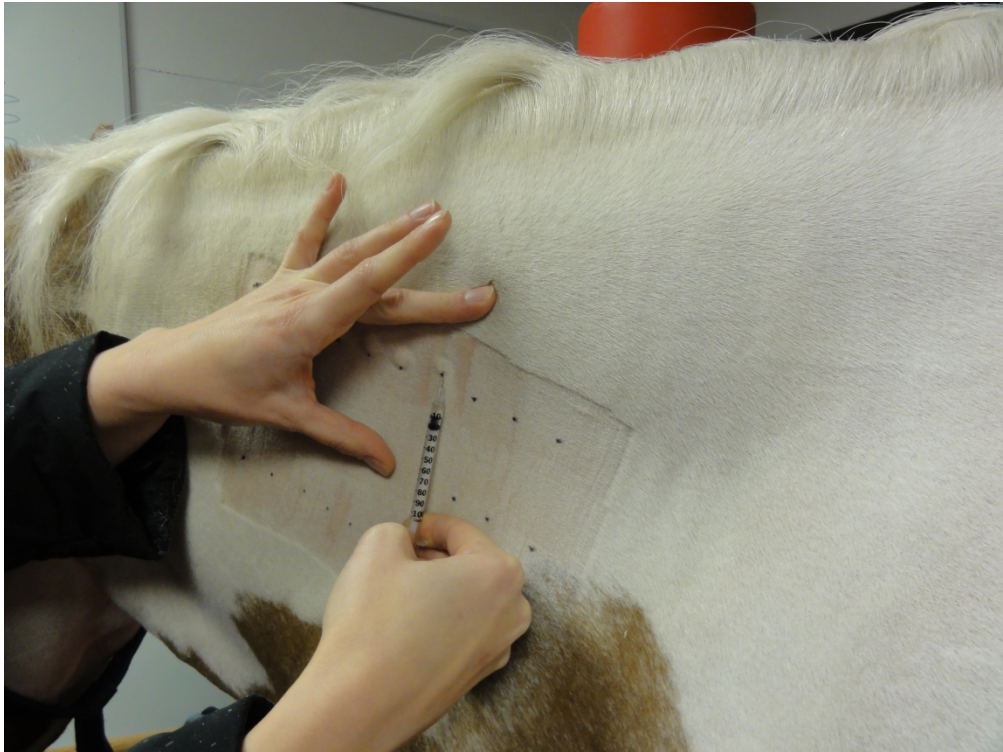

Figure 9: A sub-dermal IDAT being performed over the left-hand side of the neck in a horse.

1286x965mm (72 x 72 DPI)

Quiz

1) At what maximal temperature are lice inhibited from reproducing?

- a. 30°C
- b. 39°C
- c. 46°C
- d. 28°C

Answer: B

2) What vaccine has been suggested to minimise hypersensitivity reactions associated with insect hypersensitivity?

- a. Tetanus toxoid
- b. Equine Herpes Virus 1 + 4
- c. Equine Influenza
- d. Trichophyton spp

Answer: D

3) What feed stuffs can commonly be utilised in a dietary exclusion trial when trying to establish a food allergy in horses?

- a. Timothy Hay
- b. Lucerne nuts
- c. Meadow Hay
- d. Alfalfa

Answer: A + B

1
2
3
4
5
6
7
8
9
10
11
12
13
14
15
16
17
18
19
20
21
22
23
24
25
26
27
28
29
30
31
32
33
34
35
36
37
38
39
40
41
42
43
44
45
46
47
48
49
50
51
52
53
54
55
56
57
58
59
60

Confidential: For Review Only